

Indian Journal of Pathology and Oncology

Volume - 11, Issue - 4, Year - 2024 (www.ijpo.co.in)

Indian Journal of Pathology and Oncology (IJPO) open access, peer-reviewed quarterly journal publishing since 2014 and is published under auspices of the Innovative Education and Scientific Research Foundation (IESRF), aim to uplift researchers, scholars, academicians, and professionals in all academic and scientific disciplines. IESRF is dedicated to the transfer of technology and research by publishing scientific journals, research content, providing professional's membership, and conducting conferences, seminars, and award programs.

With the aim more...

Call for paper

We cordially invite faculty, researchers, and scholars to submission of your valuable contribution to our Upcoming issues. It is a double-blind, peer-review, and Open Access (OA) journal and accepts manuscripts as research papers, review articles, case reports, short communication, etc.

Manuscript Submission Guidelines

To submit your manuscript, first-time users click the Register button from the submission portal. If you are already a registered user, log in as an author and post your manuscript for further peer-review process. Manuscripts submitted for consideration and inclusion in upcoming issues must follow https://www.ijpo.co.in/info/author and be submitted by 2025-02-06.

Submit Manuscript

Advertisement

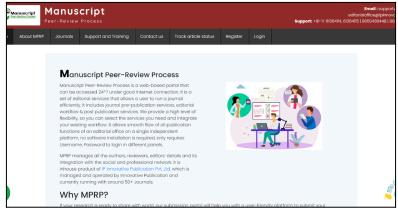

Issue - 4

CONTENTS

Editorial:

Succinate dehydrogenase (SDH)-deficient neoplasia: An update 336-337

Banushree CS*

Review Article:

Recent updates in supratentorial ependymoma with approach to integrated diagnosis: Review 338-343

Sunil Vitthalrao Jagtap*, Shubham S Jagtap, Neha N Ghadge, Vaibhav V Chavan, Abhilasha S Jadhav, Nishant D Bandolkar

Original Article:

A retrospective study of thyroid functional status in patients treated with radiation therapy over head and neck region for squamous cell carcinoma of head and neck 344-351 Ping Barman* Souray Sau Pradin Kumar Maiti

Rina Barman*, Sourav Sau, Pradip Kumar Maiti

Analysis of clinical and histopathological differences between right and left sided colon cancers 352-356 Avantika Kailu, Bawana Raina*, Chakshu Mahajan

Study of histopathological spectrum of lesions of gall bladder with clinico radiological correlation 357-363 Devide General Repeater Guiete R Kenethen Nende L Betil Genil V Lester

Devika Suresh Borade*, Sujata R Kanetkar, Nanda J Patil, Sunil V Jagtap

Utility of immunohistochemistry with CK7 and CK20 in metastatic carcinoma 364-370 *Shraddha Shankarrao Mular*, N. S Mani, Reena Bharadwaj*

Dengue virus: Investigate serological and hematological indicators for predictions 371-376 *Priya Laljibhai Bhojani**, *Preeti Jahveri, Krupali Patel, Suchita Mishara*

Expression of ERK1/2 and Bcl-2 in gastric carcinoma and their clinicopathological significance: an observational study in a tertiary care cancer hospital *377-384*

Raya Banerjee*, Srabanti Hajra, Jayanta Chakrabarti, Vilas D Nasare, Sushmita Ghosh

Reproducibility of the Bethesda system for reporting thyroid cytopathology (TBSRTC): An observational study of 100 patients *385-388*

Reena Naik, Kishori Moni Panda*, Mohd Ghouse Mohiddin

Evaluation of cortical contour of suspicious axillary lymph nodes using ultrasound among various molecular subtypes of breast cancer *389-397*

Pujitha Gadde*, Bhawna Dev, Harini Gnanavel

Case Series:

Hidden threats: Basal cell carcinoma in covered body sites: A case series 398-402 *Thulasi Jagadish*, Atira Mirza, Sudha H M*

Case Report:

Malignant granular cell tumor presenting at unusual site with rare histomorphology 403-405

Shruti Mahawar*, Anoja Aparajita, Kanhu Charan Das

Sausage on a string - two interesting case reports of dense deposit disease 406-410

Dheepa Senthil Kumar*, Subalakshmi Balasubramanian, Barathi Gunabooshanam, Ponneyin Chelvi

Alveolar soft part sarcoma with neural differentiation and aberrant TLE1 expression: A case report *411-415*

Maydhaavi Gupta*, Ashalatha Neeravari, Nirmala Chandran, Dayananda S Biligi

Myxoid glioneuronal tumor of septum pellucidum: A rare case report and review of literature 416-421

Krupa Mehta*, Riddhi Parsana, Raj Shah, Devanshi Shah, Preeti Jhaveri, Minesh Gandhi, Cherry Shah

A rare case report of primary squamous cell carcinoma of the trachea 422-425

Pragati Atulbhai Shah*, Divya Gordhanbhai Patel, Minesh Gandhi, Cherry Shah

Primary multicentric hepatic neuroendocrine tumor with bone and pleural metastasis: A case report and review of literature 426-431

Chander Dutti*, Prikshit Mittal, Gull Mohammad Bhat, Ram Krishna, Bhupendra Singh Chahar

Right lobe papillary thyroid carcinoma and associated left vagus nerve schwannoma: A rare case report 432-435

Rajesh Goud Erapuram, Manideep Billa*, Harshini Chintapenta, Sriharsha Talasila, Vaishnavi Kundaram

Autoimmune hemolytic anemia as initial presentation of acute myeloid leukemia 436-439 Alpika Shukla*, Shailendra Prasad Verma, Swasti Sinha

Case report of cytological findings of secretory carcinoma of breast in a 12-year-old girl 440-442 *Itisha Dhiman*, Chetna Jain*

Subretinal neurocysticercosis: A lesser explored manifestation of a fairly common condition 443-445

Arpit Varshney, Ruquiya Afrose, Gourik Gangopadhyay, Sayeedul Hasan Arif, Avadh Vihari Lal Sharma*

Rectal clear cell carcinoma of Mullerian origin 446-448

Jophy Varghese*, Nila Theresa Davis, Sankar Sundaram, Krishnan Nair C S

Double malignancy of prostate and testis: A rare case report 449-451

Sunil Gokhroo, Simranpreet Singh Kahlon*

A case report of hairy cell leukemia 452-455

Mamta Dhirubhai Gohil*, Divya Bambhaniya, Neema Ankur Rana, Hiral Samir Shah

Advertisement

