

Indian Journal of Pathology and Oncology

Volume - 10, Issue - 4, Year - 2023 (www.ijpo.co.in)

Indian Journal of Pathology and Oncology (IJPO) open access, peer-reviewed quarterly journal publishing since 2014 and is published under auspices of the Innovative Education and Scientific Research Foundation (IESRF), aim to uplift researchers, scholars, academicians, and professionals in all academic and scientific disciplines. IESRF is dedicated to the transfer of technology and research by publishing scientific journals, research content, providing professional's membership, and conducting conferences, seminars, and award programs.

With the aim more...

Call for paper

We cordially invite faculty, researchers, and scholars to submission of your valuable contribution to our Upcoming issues. It is a double-blind, peer-review, and Open Access (OA) journal and accepts manuscripts as research papers, review articles, case reports, short communication, etc.

Manuscript Submission Guidelines

To submit your manuscript, first-time users click the Register button from the submission portal. If you are already a registered user, log in as an author and post your manuscript for further peer-review process. Manuscripts submitted for consideration and inclusion in upcoming issues must follow https://www.ijpo.co.in/info/author and be submitted by 2025-02-06.

Submit Manuscript

Advertisement

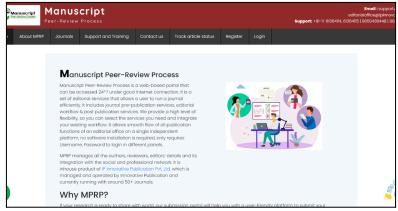

Issue - 4

CONTENTS

Editorial:

Serrated lesions of colon 332 *Bhanushree C S**

Review Article:

A walk through the process of translation: eIF4E in resected surgical margins in oral squamous cell carcinoma *333-339*

Manjeeta Mahesh Sinai Dhume*

Original Article:

Insights of hematological parameters in dengue virus-infected patients 340-345 *Tika Bahadur Thapa**, *Bibek Raj Bhattarai, Sujina Maharjan, Sushant Pokhrel, Manisha Sapkota*

Comparative role of tumor marker CA 242 and CA 19.9 in various pancreatic lesions 346-351 Akshar M Chauhan, Neeru D Dave, Darshan D Dave, Akash Khandvi*

Histopathological prognostic factors in post NACT ovarian cancers: A retrospective study 352-356 Navjot Kaur*, Rajandeep Singh Sethi, Anjali Sharma, Deepshikha Parakh, Annie Baghla

Histopathological spectrum of ovarian neoplasms - A 3 year hospital based study 357-361 V Shruthi Das*, Charumathy Kathireshan, V Prarthana Bhushan

Clinicopathological and flowcytometric analysis of platelet function in patients presenting with thrombocytopenia 362-365

Sandeep Bhandari, Meena Singrol, Lal Panay Singh*, Priyanka Verma

Diagnostic value of endometrial samples in women with abnormal uterine bleeding at a teritiary care centre 366-370

Deepthi Pidigundla*, Bhagyalakshmi Junutula, Divya E, Sridhar Y, Sivasankara Naik V

The accuracy of core needle biopsy in determining histological type and Scarf-Bloom-Richardson grade in invasive breast cancer 371-375

Mbessoh Kengne Ulrich Igor*, Salif Balde, Mamadou Ndiaye, Ndiaye Mamadou, Ka Sidy, Dem Ahmadou

Concordance between core needle biopsy and surgical excision specimen in the diagnosis of malignancy and benignity for patients with breast tumours 376-381

Mbessoh Kengne Ulrich Igor*, Balde Salif, Ndiaye Mamadou, Sow Amadou Amadi, Ka Sidy, Dem Ahmadou

Scrape cytology - Diagnostic tool in large intestinal tumors 382-386 Shashirekha Patil*, Nagarekha Kulkarni, Shanthi Manickyam, Shridevi S Hulikeri

Case Series:

Rare pathological lesions of appendix - A case series 387-391 Akhil Chandran M, Aneesha Asok*, Jayalakshmy P. S, Nisha T. G

Case Report:

Pleomorphic adenoma with lipometaplasia: Rare histology finding of a common entity 392-394 Nikhil Sanjay Deshpande*, Anil B Munemane, Ravindra Raosaheb Karle

A rare case of chondromyxoid fibroma of distal phalanx of great toe 395-397

Jyoti Kashyap, Ankur Sharma, Abhishek Dhiman, Sachin Sharma*

FIP1L1- PDGFRA positive chronic eosinophilic leukemia: A case report 398-400

Richa Bhartiya*, Sujata Agrawal, Poornakala S, Nina G Desai

Plexiform fibrohistiocytic tumor of elbow: A rare case report 401-403 Syeda Iqra Usman*, Avadh Vihari Lal Sharma, Veena Maheshwari, Murad Ahmad, Zeeshan Nahid

Adenosquamous carcinoma of prostate: An entity out of the ordinary 404-405 Mansi Agarwal, Saraswathy Sreeram*, Hema Kini

A curious case of benign ovarian teratoma with multiple malignant tranformations: A histopathologists quagmire 406-409

Ruchi Rastogi*, Gunmala Bhatnagar, Dipti Kalita

Gastric mucormycosis in an immunocompetent host: A case report 410-412 Deepti Gupta*, Nupur Trivedi, Abhimanyu Kapoor, Shefali Agarwal, Anjali Tewari

Recurrent chondrosarcoma of skull in a 15-year-old patient 413-416

Vikas Kalashiya, Tanima Mandal*, Ravi Shankar Prasad

Autosomal dominant polycystic kidney disease coming up with an unusual presentation of renal cell carcinoma on its first encounter 417-419

Anitha Padmanabhan, Asma Shoukat Masumdar*, Nitin Gadgil, Gargi Padalkar

Mucoepidermoid carcinoma with Warthin like features- rare case report 420-423 Shital Samir Joshi*, Swati Satish Kadam

Steato-hepatitic HCC with cystic degeneration mimicking as hydatid cyst 424-426 *Movva Srividya**, *Milap Shah*, *TLVD Prasad Babu*, *Amar*

Nodular hidradenoma of eyelid - A rare case with cyto-histo corelation 427-430 Shushruta Mohanty*, Sujata Panda, Samskruti Patnaik, Sheetal Sabat

Invasive solid papillary carcinoma of breast mimicking as a benign condition: Rare case report 431-433

Gopi Singh L, Reshmi Sultana, Krishna Ramavath*, Sumitra Sivakoti, Adarsha A M, Harikrishna B, Siddharth S Rao

Advertisement

