

Indian Journal of Pathology and Oncology

Volume - 10, Issue - 2, Year - 2023 (www.ijpo.co.in)

Indian Journal of Pathology and Oncology (IJPO) open access, peer-reviewed quarterly journal publishing since 2014 and is published under auspices of the Innovative Education and Scientific Research Foundation (IESRF), aim to uplift researchers, scholars, academicians, and professionals in all academic and scientific disciplines. IESRF is dedicated to the transfer of technology and research by publishing scientific journals, research content, providing professional's membership, and conducting conferences, seminars, and award programs.

With the aim more...

Call for paper

We cordially invite faculty, researchers, and scholars to submission of your valuable contribution to our Upcoming issues. It is a double-blind, peer-review, and Open Access (OA) journal and accepts manuscripts as research papers, review articles, case reports, short communication, etc.

Manuscript Submission Guidelines

To submit your manuscript, first-time users click the Register button from the submission portal. If you are already a registered user, log in as an author and post your manuscript for further peer-review process. Manuscripts submitted for consideration and inclusion in upcoming issues must follow https://www.ijpo.co.in/info/author and be submitted by 2025-02-06.

Submit Manuscript

Advertisement

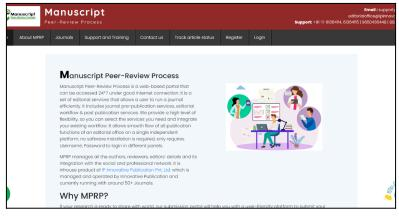

CONTENTS

Editorial:

An enigmatic rare tumor of sino-nasal cavity 112-113

Bhanushree C S*

Original Article:

Study of hamartomatous lesions along with its fatality with review of literature 114-120

Prajakta D Gonjari, Shazia Anjum, Anil R Joshi, Bharat R Sonwane*

A histopathological study of ovarian lesions in a rural medical college 121-125

Qureshi Saba Yasmeen, Sheetal Mahajan Dhule*, Piyush Prakash Narkhede, Tooba Fatima Mohammed Shafee, Ishrath Fatema

Role of mean platelet volume in patients with type 2 diabetes mellitus 126-131

Aman Thakur*, Paricha Upadhyaya, Smriti Karki, Anju Pradhan, Purbesh Adhikari, Mona Dahal

FNAC (Fine needle aspiration cytology) and histopathological correlation and reclassification of thyroid neoplasm in accordance with WHO classification 2022 132-140

Fareeda Joshi*, Shreya Hegde

Clinico-pathological correlation study in chronic kidney disease patients undergoing hemodialysis 141-147

Shruthi H Y, Pavan Kumar M, Roopashree G*

Comparative study of fine needle aspiration cytology and histopathology correlation of various thyroid lesions 148-155

Amruta Shrinivas Adhye, Sanjay Gajanan Surase, Buddheshwar Narayan Hiwale, Dnyaneshwar Ashok Doifode*

A comparative study of red cell histogram along with CBC parameters and peripheral blood smear in various anemias 156-162

Durgesh Kumar Dhakar*, Naresh N Rai

Molecular profile & clinical outcome in 121 cases - experience from a tertiary referral centre in South India 163-169

Kiruthiga K G, Anne Jennifer Prabhu*, Rekha Pai, Leni G Mathew, Dhananjayan S, Selvamani Backianathan

Case Series:

Versatality of facial artery musculomucosal flap in medium sized defects following ablation of oral cancers - A case series 170-173

Shweta Sabu*, Reshma Gafoor, Sandeep Vijay, Aswin Mullath, Linu Thomas

Case Report:

Ibrutinib induced sensorimotor neuropathy: A novel side effect 174-176

Disha Tiwari, Dipanjan Panda*, Atul Sharma, Dewesh Kishan

Biphasic synovial sarcoma with squamous differentiation in the thigh - A case report 177-181 Akanksha Hegde*, Sindhoor, Vijaya Mysorekar

Autopsy findings in a case of idiopathic pleuroparenchymal fibroelastosis: A rare entity with review of literature 182-184

Renuka Verma, Anjali Ahalawat*, Rajnish Kalra, Pinki Tomer, Sunita Singh

Pleomorphic rhabdomyosarcoma of lumbar region: A case report 185-187

S G Sudhindra, Blessy Daniel*, M Shankar

Sclerosing epithelioid fibrosarcoma- A rare entity with a challenging presentation 188-190

Purushotham Reddy, Rose Maria Thomas*

Gastric amphicrine carcinoma: A histopathological diagnostic conundrum 191-194

Smita Singh, Rushali Saxena*, Kiran Agarwal

Primary hyperoxaluria: A case report 195-197

Ankita Deshmukh*, Shweta Nemade, Ramesh Kalshetty, Anitha Padmanabhan, Nitin Gadgil

Endoscopic resection of gastric calcifying fibrous tumor: An incidental finding 198-200

Shikha Chopra*

Collision tumor of ovary - Case report 201-203

Mukilarasi K R*, Kavita V, Kavitha A

Incidental detection of teratoid benign medulloepithelioma of cilliary body of eye- A rare case report & literature review 204-206

Viral M Bhanvadia*, Ami M Shah, Swati Ravani

Cutaneous aspergillosis in a diabetic patient- A cytological encounter in FNAC 207-209

Surabhi Gautam, Mohd Feroz Alam, Bushra Siddiqui, Gourik Gangopadhyay*

Primary mucinous cystadenocarcinoma of breast with sternal metastasis: A diagnostic challange 210-212

Mauli Joshi*, Sandeep Sheth, Mahesh Patel, Priyanka Chiripal, Loma Parikh

Sebaceous cell carcinoma of the scalp in a young male: A rare case report 213-216

Saqib Ahmed, Murad Ahmad, Sayeedul Hasan Arif, Bushra Siddiqui, Mohammad Jaseem Hassan*

Letter to editor:

Simplified molecular classification of gastric adenocarcinoma: Enhanced perspectives 217-218 Anusha Thangaraja*, Veena Ramaswamy

Confluent and reticulated papillomatosis (CARP) of gougeret and carteaud 219-221

Sujata Panda, Shilpa Padhi, Deepika Sahu, Shushruta Mohanty*

Advertisement

