

Indian Journal of Pathology and Oncology

Volume - 10, Issue - 1, Year - 2023 (www.ijpo.co.in)

Indian Journal of Pathology and Oncology (IJPO) open access, peer-reviewed quarterly journal publishing since 2014 and is published under auspices of the Innovative Education and Scientific Research Foundation (IESRF), aim to uplift researchers, scholars, academicians, and professionals in all academic and scientific disciplines. IESRF is dedicated to the transfer of technology and research by publishing scientific journals, research content, providing professional's membership, and conducting conferences, seminars, and award programs.

With the aim more...

Call for paper

We cordially invite faculty, researchers, and scholars to submission of your valuable contribution to our Upcoming issues. It is a double-blind, peer-review, and Open Access (OA) journal and accepts manuscripts as research papers, review articles, case reports, short communication, etc.

Manuscript Submission Guidelines

To submit your manuscript, first-time users click the Register button from the submission portal. If you are already a registered user, log in as an author and post your manuscript for further peer-review process. Manuscripts submitted for consideration and inclusion in upcoming issues must follow https://www.ijpo.co.in/info/author and be submitted by 2025-02-06.

Submit Manuscript

Advertisement

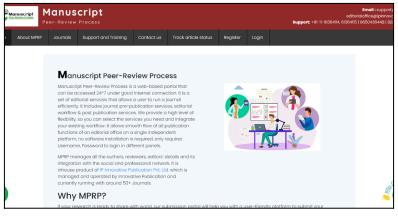

CONTENTS

Editorial:

Midline destructive lesions: A diagnostic challenge 1-2

Banushree C S*

Original Article:

A study of fine needle aspiration cytology findings with thyroid function test, anti-thyroid antibody, and clinical pathological parameters in cases of chronic lymphocytic thyroiditis 3-8 Jahnavi Marachapu*, Swati Vij

Study of refrigerated storage of blood at 4°C on automated hematological parameters & morphological changes in peripheral blood smear: A prospective study 9-14

Poornima Kadam*, Nikhita Patil, Vaibhav P Mane

Accuracy of different cytoarchitectural features in the diagnosis of papillary thyroid carcinoma by fine needle aspiration 15-28

I W G A L Malhasi*, C S Fernando, MVC de Silva

High prevalance of triple negative markers in breast cancer patients in North Maharashtra 29-33
Nilesh Jadhav, Nandkumar V Dravid, Arif Kaderi, Dhananjay Newadkar,
Arundhati Gadre, Sakshi Agrawal*

A comparative study between gel card method and manual method for Coomb's test 34-39 Christine Kharshandi*, Vaibhav P Mane

Molecular markers of the progression of conjunctival neoplastic epithelial lesions and its correlation with P16 and HPV expression 40-43

N Nikolaishvili, George Chichua, George Burkadze, Shota Kepuladze*

Sarcomas in fluid cytology: Experience from a tertiary care centre in India 44-51
Shilpa Kapoor, Kanwalpreet Kaur, Satarupa Samanta*, Paheli Maru, Priti
Trivedi

Role of hematological and inflammatory marker in granulomatous compared to non-granulomatous lymphadenitis 52-55

Faiza Samin, Faiyaz Ahmad*, Ankita Mittal, Seema Awasthi, Ariba Nasir

Case Series:

Giant schwannoma masquerading as other soft tissue tumors: A series of three cases 56-59 Neelam Sood, Siddharth Sharma*

Overdiagnosis of lobular carcinoma of breast- A review of histomorphological features and immunohistochemistry: A case series 60-63

Priyadarshini Rajkumari*, Aravind Pallipady

Histopathological findings of enucleated specimen of eye in children - A case series of 4 cases 64-68

Manoj Barman*, Naima Aziz, Junu Devi

Case Report:

An unexpected finding of bone marrow metastasis from adenocarcinoma of lower gastrointestinal tract origin: Case report 69-72

Saket Sharma*, Jhanvi Makwana, Riya Kaka, Moushumi Mandal

An unusual case of mediastinal mass with pleural and pericardial effusion 73-75

Shirley Maria Dsouza*, Purnima S Rao, Sandhya I

Cytodiagnosis of multilobulated aggressive angiomyxoma clinically mimicking sarcoma - A case report 76-79

Junu Devi, Neeharika Phukan*

Primary leiomyosarcoma of tongue: A relatively uncommon entity occurring at an exceedingly rare site 80-82

Vaanika Kaira*, Pankaj Kaira, Rohit Sharma

Primary renal leiomyosarcoma: A rare case report 83-85

Sumaira Siddiqui*, Saba Siddiqui, Syed Mohd Ahmad

Giant retroperitoneal dedifferentiated liposarcoma - A rare case report 86-88

G Gopu, Bharathi Vidhya Jayanthi, S Palaniraj*

Intriguing case of foreign body in uterine cavity 89-92

Senthilkumaran D, Hemavathy V, Valli Priyaa P*, Bharathi K. V, Banushree C Srinivasamurthy, Ramachandra V Bhat, Sujindra S

Myoid hamartoma of breast clinically masquadering as phyllodes tumor- A rare case report 93-97

Sonal Tripathi, Kachnar Varma*, Neha Sharma, Vatsala Misra

Adult granulosa cell tumor of ovary in a young female: A rare case report 98-102

Sakshi Sumedh Agrawal, Nandkumar V Dravid, Sumedh S Agrawal, Anand Tambat, Priyanka Uttam Patil*

Vulvar swelling- A rare diagnosis 103-105

Ahmad Raza*, Sumaiya Irfan, Noorin Zaidi, Nirupma Lal

A rare case of inclusion body fibromatosis 106-107

Maria Reji*, Sonia Mary Thomas, Jessy M M

Acrokeratosis verruciformis of Hopf: A rare case report 108-111

Sujata Panda, Deepika Sahu, Shilpa Padhi, Shushruta Mohanty*

Advertisement

