

Indian Journal of Pathology and Oncology

Volume - 9, Issue - 4, Year - 2022 (www.ijpo.co.in)

Indian Journal of Pathology and Oncology (IJPO) open access, peer-reviewed quarterly journal publishing since 2014 and is published under auspices of the Innovative Education and Scientific Research Foundation (IESRF), aim to uplift researchers, scholars, academicians, and professionals in all academic and scientific disciplines. IESRF is dedicated to the transfer of technology and research by publishing scientific journals, research content, providing professional's membership, and conducting conferences, seminars, and award programs.

With the aim more...

Call for paper

We cordially invite faculty, researchers, and scholars to submission of your valuable contribution to our Upcoming issues. It is a double-blind, peer-review, and Open Access (OA) journal and accepts manuscripts as research papers, review articles, case reports, short communication, etc.

Manuscript Submission Guidelines

To submit your manuscript, first-time users click the Register button from the submission portal. If you are already a registered user, log in as an author and post your manuscript for further peer-review process. Manuscripts submitted for consideration and inclusion in upcoming issues must follow https://www.ijpo.co.in/info/author and be submitted by 2025-02-06.

Submit Manuscript

Advertisement

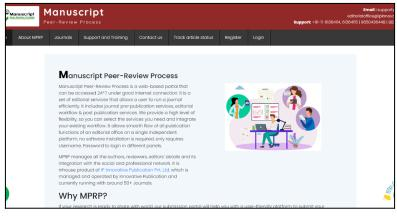

CONTENTS

Original Article:

Immunohistochemical phenotype of fallopian tubes in patients with different grades of serous ovarian carcinoma 301-305

Tamar Dzotsenidze, Arsen Gvenetadze, Mariam Gachechiladze, George Burkadze, Shota Kepuladze*

Histopathological spectrum of testicular lesions in a tertiary care hospital 306-311

Shikha Sharma, Sarita Asotra*, U. K. Chandel

Advantages of the cell block technique over the FNAC and correlation with histopathology of most prevalent breast lesions in the community at the tertiary care center 312-317

Divya Prakash, Omkar Rama Krishna Puvvala*, Vivek Kumar Nuguri, Priyanka Venkatapathappa

Distribution of tumor-associated macrophages and M1/M2 polarization in different types and grades of ovarian tumors 318-321

Rusudan Devadze, Arsen Gvenetadze, George Burkadze, Shota Kepuladze*

Role of arginase 1 immunohistochemical marker in differentiating hepatocellular carcinoma from other primary and secondary carcinomas of the liver, a tissue microarray study 322-327

Dina H Elzeftawy, Ibrahim M Elshawaf, Wagdi F Elkashef, Shaimaa M Yussif*

Case Report:

Small cell lung carcinomaMultiple metastases in Inguinal node and Anterior abdominal wall -A rare presentation and FNAC diagnosis - an oddity in rarity 328-330

N Jeyalakshmidevi*, S. Angelin Melba, T. M. Vincy, Sofiya N, Vijay Sathish Kumar I

Clinical dielema-epithelial myoepithelial carcinoma- rare presentation 331-333

Lakshmi Venkitaraman*, Farha A V, Anitha Kumari, Smitha Paulson

Recurrent clear cell sarcoma and its responsiveness to chemoradiation 334-337

Anju Bansal*, Manveen Kaur, Gunjesh Kumar Singh, Ravindra Singh Mohil

A dormant yet belligerent tumour, the sinonasal adenoid cystic carcinoma- A case report 338-341 P Apoorva, Chenchulakshmi Vasudevan*, Adarsh Sanikop

MED 12 gene mutation in a case of bilateral giant juvenile fibroadenoma 342-346

Mrudula Sudula*, Meda Tejaswi, Naushaba Tazeen, Tasneem Fathima

Synchronous endometrioid carcinoma of endometrium and ovary: A case report 347-349

V. Lavanya*, S Dhanalakshmi

Florid vascular proliferation of colon: An incidental finding in intussuscepted bowel with underlying adenocarcinoma 350-352

Anusha Prakash Kulkarni, Kala Gnanasekaran Kiruthiga*, Aparna Joshi, Avinash Pradhan Primary pulmonary NUT midline carcinoma and its diagnostic challenges: A case report 353-356 Usha Ganugapati, Dominic Ong*

A pediatric case of anaplastic pleomorphic xanthoastrocytoma (Grade 3) 357-359 Saket Sharma*, Neema Rana

Sarcomatoid carcinoma metastasis to bone marrow with unknown primary 360-363 Rekha Nirwan, Rateesh Sareen*, G.N. Gupta

ATT associated DRESS syndrome in a patient of multidrug resistant tuberculosis diagnosed on lymph node FNAC 364-366

Sankar K*, Anil Sharma, Shalini Mullick

Xanthogranulomatous osteomyelitis of Tibia in a case of 43 years old male patient: A rare entity diagnosed in a tertiary care hospital 367-368

Sarbashis Hota*, Sukanya Ghosh, Urvee Sarkar

A tragic end of rare variant of osteosarcoma - A case report 369-372

Geethamala K*, Srinivasa Murthy

Distal phalanx intraosseous epidermoid inclusioncyst: A rare thing! 373-377

Garima Pathak*, Rashi Ahuja Gulati, Hem Kumar Joshi, Paramveer Singh Sabharwal

Autosomal recessive polycystic kidney disease (ARPKD) in fetus: Autopsy based approach 378-381 Lipika Behera, Shilpa Padhi, Swetambari Acharya, Shushruta Mohanty*

Choroid plexus carcinoma: A case report 382-385

V Shruthi Das*, V Prarthana Bhushan, Charumathy Kathireshan

Placental mesenchymal dysplasia- A case report 386-388

Durre Aden*, Adil Aziz Khan, Sufian Zaheer, Mukul Singh

Short Communication:

Quality improvement & ethical issues in laboratory medicine 389-391 Swati Raj*

Letter to editor:

Cytokine release syndrome as a consequence of check point inhibitors nivolimumab and iplimumab 392-394

Amrita Shah, Pradeep Rangappa, Ipe Jacob*, Karthik Rao, Neelesh Reddy

Advertisement

