

### **Indian Journal of Pathology and Oncology**

Volume - 9, Issue - 3, Year - 2022 (www.ijpo.co.in)

Indian Journal of Pathology and Oncology (IJPO) open access, peer-reviewed quarterly journal publishing since 2014 and is published under auspices of the Innovative Education and Scientific Research Foundation (IESRF), aim to uplift researchers, scholars, academicians, and professionals in all academic and scientific disciplines. IESRF is dedicated to the transfer of technology and research by publishing scientific journals, research content, providing professional's membership, and conducting conferences, seminars, and award programs.

With the aim more...

#### Call for paper

We cordially invite faculty, researchers, and scholars to submission of your valuable contribution to our Upcoming issues. It is a double-blind, peer-review, and Open Access (OA) journal and accepts manuscripts as research papers, review articles, case reports, short communication, etc.

#### **Manuscript Submission Guidelines**

To submit your manuscript, first-time users click the Register button from the submission portal. If you are already a registered user, log in as an author and post your manuscript for further peer-review process. Manuscripts submitted for consideration and inclusion in upcoming issues must follow https://www.ijpo.co.in/info/author and be submitted by 2025-01-20.

#### **Submit Manuscript**

#### **Advertisement**

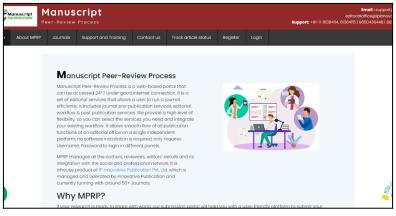

#### **CONTENTS**

#### **Editorial:**

Algorithmic approach of immunohistochemistry in metastatic carcinoma of unknown primary site 206-207

Banushree C S\*

#### **Original Article:**

Nuclear morphometry is a superior prognostic predictor in comparison to histological grading in renal cell carcinoma: A retrospective clinico-pathological study 208-215

Shruti Agrawal\*, Nikunj Jain

The role of hematological biomarkers, coagulation profile and CRP (c-reactive protein) in COVID-19 patients in private health care sector 216-219

Sneha Aditi\*, Roushni Kumari, Abdul Aziz

A histopathological study of spectrum of splenic lesions- An eleven year analysis of clinical and pathological aspects of splenectomy specimens in a tertiary care hospital 220-226

Namratha R\*, Vijaya B, Karthika Bhadran

Changing faces and habitat of mucormycosis epidemic in sequential COVID waves 227-231

Aarti Tyagi\*, Shweta Grover, Rani Bansal

Cytomorphological study of cervical Pap smear based on the Bethesda system 2014 232-237 Sinchana KM\*, Meena N Jadhav, Shreekant K Kittur

Evaluation of prognostic role of tumour budding in breast carcinoma and its correlation with known clinicopathological parameters 238-242

Mandakini Patel, Vishakha Gupta\*

Role of HER2/neu expression in premalignant and malignant lesions of uterine cervix 243-247 M Vijayalakshmi\*, Sharmila Thilagavathy N, Rani K

Targeted NGS analysis of the canonical genes in 274 Indian patients with suspected myeloproliferative neoplasms: An Indian diagnostic laboratory's perspective 248-252

Ketki Kelkar\*, Siddharth Anand, Nikita Somani, Vijay Ramanan, Shatakshi Ranade, Kunal Patil, Trupti Ragte-Wathare, Priyanka Gangodkar, Kavita Khatod, Meenal Agarwal, Nikhil Phadke

Comparing the efficacy of xylene and kerosene oil as a clearing agent during processing and staining in histopathology 253-260

Manbeer Singh\*, Amit Kumar Singh, Jappreet Kaur

#### **Case Report:**

Fore-arm rhabdomyosarcoma in neurofibromatosis type 1: A unique case 261-265 Vikas Kakkar, Dheeraj Makkar\*

Gastrointestinal clear cell sarcoma-like tumour [CCSLGT] in an elderly patient - A rare case report 266-268

Sakthidasan Chinnathambi P\*, Anitha Burra, Jayashankar Erukkambattu

#### Melanocytic nevus presenting as perianal skin tag 269-270

Ahmad Al Malki, Hasan Al Solami, Nasser Idrees, Khalid Al Aboud\*

#### A unique case of HCC presenting as oral cancer 271-273

Mahesh Kalloli, Ankit Gupta\*, Rashmi S Patil, Chenchulakshmi Vasudevan, Sanjiti Madan

#### Adenoma malignum of cervix - A case report 274-276

Srinidhi R\*, Veena Ramaswamy, Tejaswini B N, Sowmya B U

Ovarian leydig cell tumor- A rare presentation without features of and rogenization 277-278

Bhavya J Menon\*, Girija C

#### Osseous choristoma: Report of two cases in oral cavity 279-281

Vaishali J Pol, Pradipta R Patil, Jaydeep N Pol\*

#### Küttner's tumour of the parotid gland- an uncommon entity 282-284

Shruthi Panduranga\*, Harisha V

## A case of disseminated candidiasis in an immunocompromised patient masquerading as adrenocortical carcinoma 285-287

Ambili R Nath\*, Lillykutty Pothen, Jessy M M

## Hodgkin lymphoma of skin masquerading as inflammatory breast carcinoma - A rare case report 288-291

Sakthidasan Chinnathambi P\*, Bharath Kumar

# Primary hepatic neuroendocrine tumor with sarcoid like granulomas: A case report 292-295 Pankaj Kumar\*, Sunil Kumar, Kim Vaiphei, Rajender Kumar

#### **Short Communication:**

#### Benign mucinous metaplasia of prepuce- A case report 296-297

Kavitha A\*, Kavita V, Priyanka R M

#### Systematic review on PDL-1 exression in human cancer 298-300

Abishek Chakkaravarthi Moorthy\*, Vindu Srivastava

#### **Advertisement**

