

# **Indian Journal of Pathology and Oncology**

Volume - 8, Issue - 4, Year - 2021 (www.ijpo.co.in)

Indian Journal of Pathology and Oncology (IJPO) open access, peer-reviewed quarterly journal publishing since 2014 and is published under auspices of the Innovative Education and Scientific Research Foundation (IESRF), aim to uplift researchers, scholars, academicians, and professionals in all academic and scientific disciplines. IESRF is dedicated to the transfer of technology and research by publishing scientific journals, research content, providing professional's membership, and conducting conferences, seminars, and award programs.

With the aim more...

## Call for paper

We cordially invite faculty, researchers, and scholars to submission of your valuable contribution to our Upcoming issues. It is a double-blind, peer-review, and Open Access (OA) journal and accepts manuscripts as research papers, review articles, case reports, short communication, etc.

## **Manuscript Submission Guidelines**

To submit your manuscript, first-time users click the Register button from the submission portal. If you are already a registered user, log in as an author and post your manuscript for further peer-review process. Manuscripts submitted for consideration and inclusion in upcoming issues must follow https://www.ijpo.co.in/info/author and be submitted by 2025-02-06.

#### Submit Manuscript

### **Advertisement**

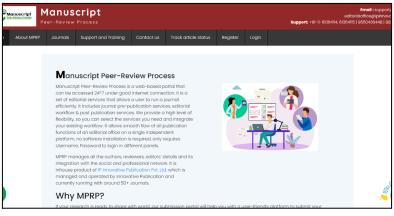

#### **CONTENTS**

#### **Editor Desk:**

From the Editor's Desk 429-430

Ranjan Agrawal\*

#### **Editorial:**

Hypocalcemia with imatinib treatment in chronic myeloid leukemia patients 431-432 Iffat Jamal\*

# **Original Article:**

Correlation of glycosylated hemoglobin with urinary albuminuria for early detection and progression of nephropathy in patients with type 2 diabetes millitus 433-436

Rashmi G S Basavaraj, Ravikumar Malladad\*

Correlation of ER PR receptors with other prognostic parameters of breast carcinoma 437-442 Nekta Anand, Vishrabdha Rahul Pawar\*, Shahnaz Zaidi

Milan scoring system in the diagnosis of salivary gland lesions for assessment of risk of malignancy 443-446

Bhavana Grandhi\*, B Syamsundara Rao, N Mohan Rao, G V Sunandha

Histopathological study of cervical lesions in a tertiary health care centre in south India 447-451 K Sathiyamurthy\*, S Waheeda, N Sangeetha

Hematological changes in hypothyroidism and hyperthyroidism in a dults 452-456

Nalini V Kadgi, Seema G Chauhan\*, Leena A Nakate

Histochemical Localization of Bio-macromolecules in Cestode (Raillietina sp.) infected country fowls (Gallus domesticus) in India 457-460

Arkaprava Mandal, N C Patra\*, S Pradhan, R N Hansda, Samiran Mondal, S K Mukhopadhayay, DP Isore, Chiranjeeb Dey

D Dimer - Prognostic indicator for disease severity in patients hospitalised with COVID 19 461-464

Vineet Banga\*, Stuti Jain

Update: Primary immunodeficiency disorders among north Indian children 465-472

Rakesh Kumar Deepak\*, Prabin Kumar, Abhinav Saurabh, Narendra Bagri, Sonia Verma

Ki-67 expression in human oral squamous cell carcinoma 473-477

Chandrakanta, Pooja Nagayach, Ritu Sonkar, Rajni Bharti, Harendra Kumar\*

Ki67 and P53 expression in breast cancer and their correlation with clinicopathological parameters 478-484

Sukanya Gogoi\*, Bandita Das, Mondita Borgohain, Gayatri Gogoi, Jayanta Das

## Histomorphological spectrum of intracranial space occupying lesions: Experience at tertiary care centre 485-491

Devika S Kinkhede, Saroj A Meshram\*, Sanjay N Parate, Dinkar T Kumbhalkar, Shilpa P Tathe, Archana A Randale

# Histopathologic pattern of ovarian masses in Usmanu Danfodiyo university teaching hospital, Sokoto, Nigeria 492-496

Usman Bello\*, Umar Amina Gambo, Hassan Ibrahim, Aminu Abbas, Muhammad S Haruna, Umar Mohammed, Aliyu Salihu

## **Case Report:**

Cystic lymphangioma over the sternum: An extremely rare and atypical localization 497-499 Narendra R Patil, Uttara K Aloorker\*

## Neuroendocrine carcinoma admixed adenocarcinoma of cervix: A case report of young female 500-502

Lal Chand Mittal\*

Nodular hyperplasia of parathyroid gland in chronic kidney disease - A case report 503-507 Dipti S Jadhav\*, Sawant Smita A

# Liquid based cytology and immunohistochemistry on cytosmears based diagnosis of letterer-siwe disease in a 40 year male 508-511

Fatima Khan, Vaibhav Gupta, Devanshi Dubey, Preeti Agarwal\*

## Eosinophilic endometrial metaplasia - case report and brief literature review on its immunohistochemical characteristics 512-514

Karthikesh Jayakumar, Barani Karikalan\*, Srikumar Chakravarthi

#### Pleomorphic lipoma: A rare entity 515-517

Shushruta Mohanty, Meenakshi Mohapatro, Goutami Das Nayak\*

#### Mixed mucinous carcinoma of breast - A case report 518-521

Mohini Gupta\*, Mary Lilly S, A Josephine, Vinutha Gali

#### Serous borderline tumour of the peritoneum- A rare entity 522-525

Sandhyarani Mahadev Kanna\*, Nidha Gaffoor, Himasree E, Nikhil P V, Archana Shetty, Supriya Sandeepa, Bhargavi K N

# Retroperitoneal teratoma with malignant somatic transformation: Tumor within a tumor 526-529

Mamta V Kripalani\*, Rakhi V Jagadale, Makarand V Khochikar

## Verruciform xanthoma in groin - A case report 530-532

Nirmala Gaikwad\*

# Spindle cell oncocytoma, a misdiagnosed rare entity of the pituitary - A case report with review of literature and special emphasis on the morphological differentials 533-537

Gittwa Vatsaraj Kottangal\*, Lilly Madhavan, Shalini Kuruvilla, Kavitha Kanjirakadu Parameswaran, Shehla Basheer Kollathodi

# **Advertisement**

