

Indian Journal of Pathology and Oncology

Volume - 8, Issue - 1, Year - 2021 (www.ijpo.co.in)

Indian Journal of Pathology and Oncology (IJPO) open access, peer-reviewed quarterly journal publishing since 2014 and is published under auspices of the Innovative Education and Scientific Research Foundation (IESRF), aim to uplift researchers, scholars, academicians, and professionals in all academic and scientific disciplines. IESRF is dedicated to the transfer of technology and research by publishing scientific journals, research content, providing professional's membership, and conducting conferences, seminars, and award programs.

With the aim more...

Call for paper

We cordially invite faculty, researchers, and scholars to submission of your valuable contribution to our Upcoming issues. It is a double-blind, peer-review, and Open Access (OA) journal and accepts manuscripts as research papers, review articles, case reports, short communication, etc.

Manuscript Submission Guidelines

To submit your manuscript, first-time users click the Register button from the submission portal. If you are already a registered user, log in as an author and post your manuscript for further peer-review process. Manuscripts submitted for consideration and inclusion in upcoming issues must follow https://www.ijpo.co.in/info/author and be submitted by 2025-02-06.

Submit Manuscript

Advertisement

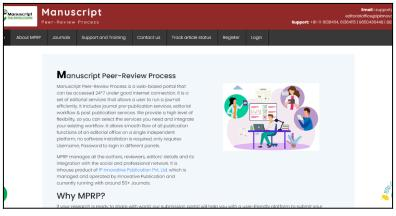

CONTENTS

Editor Desk:

From Editor's Desk 1-2

Ranjan Agrawal

Editorial:

Atypical chronic myeloid leukemia: A brief overview 3-4

Iffat Jamal

Review Article:

BRCA1 and Ki-67 in breast cancer: A review 5-9

Minnu Sibby, Bhavani Krishnamurthy, Nafeesa Banu, Sowmya Srinivasan

Original Article:

Suspected SARS-Cov-2 reinfections in health care workers from Assam, India: Are they true reinfections? 10-16

Gayatri Gogoi, Mandakini Das, Biswajyoti Borkakoty, Mondita Borgohain, Anup Kumar Das

Pattern of granulomatous skin lesions in a tertiary care centre of western Uttar Pradesh 17-20

Neharica Joshi, Ranjan Agrawal, Anjana Arya, Nitesh Mohan, Bharat Chandra Choudhary

Spectrum of uncommon malignancies in pleural fluid cytology: A study from a tertiary care center in South India 21-25

Priya Dharmalingam, Baalu Sadasivan, Malathi Mukundapai, Ashwini Nargund, Soumya Alashetty

Clinicopathological study of Tubo ovarian masses- A study of 110 cases 26-31

Sunita Bhargava, Gunjan Bhatia

Real time ultrasound guided fine needle aspiration cytology of intra-abdominal and intra-pelvic masses- synergistic approach of radiologist and cytopathologist for better cellular yield 32-44

Sweta Sinha, Vatturi Venkat Satya Prabhakar Rao, Bhaskar Bhuvan L P,

Muthu R E A, Muralidhar Bora

Morphological types of anaemia integrated with distribution of red cell and platelet indices: Study in a rural tertiary healthcare centre 45-49

Archana Shetty, Anindita Saha, Komala H N

Impact of COVID 19 pandemic on blood transfusion services at a rural based district Hospital Blood-Bank, India 50-54

Divya N S, Vanishree H R, Sharat Kumar B Jaikar

A study of transfusion transmissible infections in blood donors in blood bank of north Gujarat 55-58

Sanjay C Chauhan, Piyush K Solanki

A histopathological study of urinary bladder neoplasms 59-63

Preeti N Jhaveri, Seva V Makwana, Kishan K Oza, Cherry K Shah

To evaluate the efficacy of the cytology as an initial diagnostic procedure and the ability to distinguish between benign & malignant lesions 64-67

Dupinder Kaur, Pooja Agarwal

To evaluate the sensitivity of cytological examination of endobronchial biopsy, BAL, bronchial brushing and sputum in diagnosing lung carcinoma 68-70

Surekha Sharma, Jai Singh

Practical insight into the current management of chemotherapy induce nausea and vomiting: An indian survey 71-74

Sagar Bhagat, Saiprasad Patil, Hanmant Barkate

Role of MUM-1 immunohistochemistry in prognosis of primary gastrointestinal diffuse large cell lymphoma 75-78

Pawan Nikhra, Kavita Gupta, Prachi Gupta, Preeti Agrawal

Evaluation of cytokines during the loosening of prosthesis in knee and hip replacements 79-86

Rakesh Kumar Deepak, Abhinav Saurabh, Lata Kumari, Deepak Gautam, Rajesh Malhotra

Spectrum of lesions of head and neck in a medical college of North India 87-93

Honey Bhasker Sharma, Nikhilesh Kumar, Megha Bansal, Monika Gupta

Comparative study between conventional and field-infield techniques in early-stage breast cancer radiotherapy 94-99

Leena Gupta Ligu, Vikas Jagtap, Mouchumee Bhattacharyya

Pitfalls in cytological diagnosis of mucinous carcinomas of breast 100-103

Archana Shivamurthy, Padmapriya Jaiprakash, Geetha Vasudevan, Ranjini Kudva, Manna Valiathan

Study of prognostic indicators and Her2neu expression in gastric adenocarcinomas - A tertiary care centre study 104-110

Binal N Patel, Rachana Lakhe, Ravi M Swami, Ravindra Nimbargi

Immunohistochemical expression of ER, PR, HER2, Ki67, CK5/6 and BRCA1 in non familial breast cancer and its correlation with clinico-pathological parameters 111-119

Neha Bagga, Preeti Agarwal, Rajat Kumar Tuteja, Raj Mehrotra, Kul Ranjan Singh

Sero-positivity of transfusion transmitted infections and reactive donors response to counselling among healthy blood donors 120-127

Divya N S, Vanishree H R, Sharat Kumar B Jaikar

A clinicopathological analysis of non-infectious granulomatous dermatoses 128-132

Seema Bijjaragi, Aarthy C N, Gautam Balaram, Melanie Pinto

Spectrum of ovarian tumors in a tertiary care hospital 133-139

Priyanka D Dhende, Lalita Y Patil, Kusum Jashnani

Exfoliative cytology of different body fluids- an important aid to primary diagnosis 140-147

Avani Tiwari, Ajay Singh Thakur, Pradeep Chandrakar, Amit Choraria, Vivek Choudhary

To develop cytology procedure as a routine and to get familiar with cytological appearances of the commonly encountered cervical and vaginal lesions 148-151

Dupinder Kaur, Pooja Agarwal

Case Report:

Bilateral proptosis as an early manifestation of juvenile myelomonocitic leukemia in an African child 152-154

Irene Pecorella, Nunzia Manna, Valeria Calbi, Venice Omona, Tom Richard Okello

Unusual presentation of a common tumor 155-158

Prachi Nayak, Asha Mary George, Atul Goel

An unusual case of peripheral ossifying fibroma of the hard palate 159-161

Shivali Sehgal, Mohammad Jaseem Hassan, Sabina Khan, Nehal Ahmad, Sujata Jetley

Clear cell sarcoma in pelvic region - case report 162-165

Poonam Dambhare Wasnik, Nighat Hussain, Narendra K Bodhey, Sarojkumar Pati

Mixed phenotypic (T cell/B cell) lymphoblastic lymphoma of synovium, report of the first case with discussion on potential diagnostic pitfalls 166-169

Lakshmikanth Ramiah Madanagopaal, Priya Subashchandrabose, Ganesan S P

An unusual case of a solitary fibrous tumor showing dense collagenisation mimicking osteoid & aberrant SATB2 positivity: A diagnostic pitfall 170-172

Angad Singh, Debdeep Dev

Advertisement

