

Indian Journal of Pathology and Oncology

Volume - 7, Issue - 4, Year - 2020 (www.ijpo.co.in)

Indian Journal of Pathology and Oncology (IJPO) open access, peer-reviewed quarterly journal publishing since 2014 and is published under auspices of the Innovative Education and Scientific Research Foundation (IESRF), aim to uplift researchers, scholars, academicians, and professionals in all academic and scientific disciplines. IESRF is dedicated to the transfer of technology and research by publishing scientific journals, research content, providing professional's membership, and conducting conferences, seminars, and award programs.

With the aim more...

Call for paper

We cordially invite faculty, researchers, and scholars to submission of your valuable contribution to our Upcoming issues. It is a double-blind, peer-review, and Open Access (OA) journal and accepts manuscripts as research papers, review articles, case reports, short communication, etc.

Manuscript Submission Guidelines

To submit your manuscript, first-time users click the Register button from the submission portal. If you are already a registered user, log in as an author and post your manuscript for further peer-review process. Manuscripts submitted for consideration and inclusion in upcoming issues must follow https://www.ijpo.co.in/info/author and be submitted by 2025-01-26.

Submit Manuscript

Advertisement

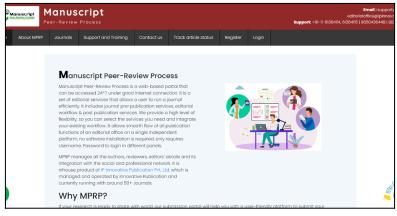

CONTENTS

Editorial:

From Editor's Desk 511-512

Ranjan Agrawal

Review Article:

Immunohistochemical analysis of ki 67 in breast carcinoma- A survey in Indian population 513-518

S Sabhari Priya, Sandhya Sundaram, Karunagaran, V Pavithra

The possible immunopathogenesis of SARS-Cov-2 Infection - A review of immune changes in patients with COVID-19 519-526

Syeda Hajra Fatima, Uzma Viquar, Tasleem Ahmed, Munawwar Hussian Kazmi

Original Article:

Thyroid lesions - cytological evaluation by bethesda system 527-531

Shete Smita S, Kanchan Tamane, Pandit G A, Manali Patil, Prakash Kharat, Manasee Bendre

Observational study to compare histologically confirmed benign and malignant papillary neoplasm with demographic parameters and features of neoplasm 532-536

Garima Vijayvergiya, Leena P Naik, Kanchan S Kothari

Study of hormone receptor status and HER/2-neu expression in breast malignancies and its implication in molecular subtyping in a tertiary care hospital 537-542

Nirmal Daniel, Mangala Goneppanavar, Sowmya Srinivasan, Anandraj Vaithy K

Correlation of peripheral smear with RBC indices and RBC histogram in the diagnosis of anemia 543-549

Lori Swami, Nainshi Bhatt, Gloria Khumanthem, Isha Bansal, Sheetal Sale, Vaibhav Mane

Placental pathology in intrauterine growth retardation 550-555

Ranoji Vijaysing Shinde, Roopa R Shinde, R Logamurthy, Hamid Mubashar Mohamed Mubasher

Extend of neuroendocrine differentiation in adenocarcinoma prostate needle biopsies 556-560 Girija C, Feroze M

Histopathological study of ovarian tumours in a tertiary healthcare centre of southern Rajasthan 561-566

Pranshu Sharma, Pranveer Singh Rao, Narendra Mogra, Khushbu Talreja

Histopathological study of endometrial samples in abnormal uterine bleeding 567-570

Prathipaa R, Divya J

Evaluation of blood donor pre-donation deferral causes in ESIC Medical College Hospital, Chennai, Tamilnadu 571-575

Sivaramakrishnan A, Meenakshisundaram K, Rajeswari T

Sero-prevalence and trends of transfusion transmissible infections among blood donors in a rural tertiary care centre- A 7 years study 576-581

Divyashree B N, Saranya Sankar, Raja Manoj Khanna

Diagnostic utility of CD56 in differentiating papillary thyroid carcinoma from other lesions of thyroid 582-589

Khatija Shameem, Syeda Khadija Fatima, Bhavani Myla

Demographic evaluation and outcome of the early breast cancer patients undergoing breast conservation surgery as the primary modality of management - A single institutional experience at a medical teaching hospital 590-592

Dinesh Shet, Rohan Chandra Gatty, Reshmina C C D'Souza

Thyroid lesions reporting using TBSRTC reporting system and cytohistopathological correlation-An experience at a tertiary care hospital 593-600

Swarupa Ravuri, Saritha Karre, Venu Patel, Jayashankar Erukkambattu

Cytological profile in diagnosis of lung lesions and comparison with gold standard lung biopsy (TBLB) 601-608

Gaurav Tyagi, Ajay Malik, Sharmila Dudani

Histopathological study of cervix in hysterectomy specimen 609-612

Falguni V Mewada, Shaila N Shah

Breast carcinoma histopathological correlation with molecular classification: A comparative study 613-619

Savita Soni, Neha Sethi, Aradhana Gupta, Ankita Singh Srivastava

Study of the frequency and distribution of various types of leukemia among the patient coming to Sir T. hospital Bhavnagar 620-624

Bharti S Sansiya, Dipti Patel

Effect of room temperature and refrigerated storage on automated hematological parameters 625-630

Sree Ramya D, Nagalakshmi Vijayambika J, Eswari V

Dosimetric changes and interfraction anatomical variations during high dose rate brachytherapy of cervical cancers- Can replanning be avoided? 631-635

M S Athiyamaan, C H Sridhar

Secretory Cell OUT growth (SCOUT), Serous Tubal Intraepithelial Carcinoma (STIC) and P53 expression in fallopian fimbriae of ovarian serous tumors- A tertiary care center study 636-642 R Aswathi, P S Jayalakshmy

A histo-pathological study with an emphasis on stratification of pigmented lesions of the skin 643-649

Ishant Anand, Sandhya Ilanthodi, P N Girish, Muktha R Pai

Case Report:

Newly recognized face of cervical cancer: Gastric type of Mucinous adenocarcinoma- A case report and brief literature review 650-653

Manjula V K, Jyoti P Dekate

Micro-invasive squamous cell carcinoma of gastro-esophageal junction in a teenage female: A rare case report 654-656

Kafil Akhtar, Mohd Talha, Sadaf Haiyat, Habeeb Raza

Juvenile Myelomonocytic Leukemia (JMML) presenting as bilateral periorbital swelling in a ten year old - A case report 657-660

Poonam Arora, Manisha Jain, M L Gupta

Metaplastic carcinoma of breast: A rare histological entity 661-664

Archana Buch, Prachi Khandekar, Tushar Kambale, Kanika Jain

Hymenal tag; a clue to the diagnosis of vaginal polyp: A case report of primary vaginal melanoma mimicking an undifferentiated pleomorphic sarcoma 665-668

Vinu Sugathan, Latha K Abraham, Sunitha Thomas, V P Paily, Susan John

Granulocytic sarcoma presenting as a palpable breast lump in a 13-year-old female as a relapse of AML 669-673

Toyaja Jadhav, Ganesh Pendkur, Puneet Baveja

Primary primitive neuroectodermal tumor of the kidney: A rare case report and review of literature 674-677

Vidya Rekha R Kamath, Teerthanath S, Rajeev T P

Advertisement

