

Indian Journal of Pathology and Oncology

Volume - 6, Issue - 1, Year - 2019 (www.ijpo.co.in)

Indian Journal of Pathology and Oncology (IJPO) open access, peer-reviewed quarterly journal publishing since 2014 and is published under auspices of the Innovative Education and Scientific Research Foundation (IESRF), aim to uplift researchers, scholars, academicians, and professionals in all academic and scientific disciplines. IESRF is dedicated to the transfer of technology and research by publishing scientific journals, research content, providing professional's membership, and conducting conferences, seminars, and award programs.

With the aim more...

Call for paper

We cordially invite faculty, researchers, and scholars to submission of your valuable contribution to our Upcoming issues. It is a double-blind, peer-review, and Open Access (OA) journal and accepts manuscripts as research papers, review articles, case reports, short communication, etc.

Manuscript Submission Guidelines

To submit your manuscript, first-time users click the Register button from the submission portal. If you are already a registered user, log in as an author and post your manuscript for further peer-review process. Manuscripts submitted for consideration and inclusion in upcoming issues must follow https://www.ijpo.co.in/info/author and be submitted by 2025-01-20.

Submit Manuscript

Advertisement

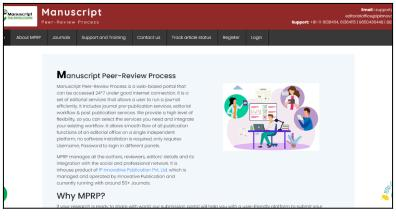

CONTENTS

Null:

From the editor's desk

Ranjan Agrawal

Laboratory accreditation in India including latest ISO/IEC 17025:2017: An overview 1-8 Nimai Chand Patra, S.K. Mukhopadhayay

Histopathological and morphometric analysis of surgically resected thoracic aortic aneurysm due to bicuspid aortic valve disease (BAVD) 9-15

A. Sathish Selvakumar, Sudheer Arava, Ruma Ray, S.K. Choudhary

Histopathological study of tumours of bones and joints 16-24

Gururajaprasad C, Damodaran A. M

Analysis of macrocytosis in a tertiary care hospital of North India 25-27

Noora Saeed, Sayeedul Hasan Arif, A.R. Piyush, Aeman Khalid, Saima Khan

A study of morphological spectrum of upper gastrointestinal tract lesions by endoscopy and correlation between endoscopic and histopathological findings 28-34

Deepa Rani, Stuti Bhuvan, Atul Gupta

Fungal rhinosinusitis: A clinicomorphological study in a tertiary institute 35-38

G. Anushuya, Aja Chandramohan, Ponnusamy Karkuzhali, Manickam Saraswathi

Cytokeratin expression is unrelated to hormone receptor expression in breast carcinoma 39-46 Divya Sharma, Nita Khurana

The eukaryotic initiation factor 4E (eIF4E) as a predictive biomarker in the negative margins of resected head and neck and oral cancers: Is there a role for tailoring adjuvant radiotherapy 47-51 Bindhu Joseph, Rekha V Kumar, Champaka G, Ashok Shenoy, Sabitha K. S

Histopathological spectrum of renal tumors in nephrectomy specimens 52-56

Madhu Kumar R, Meghana P, Vidya Vasudev, Bharathi M

Study of expression of vascular endothelial growth factor and histomorphological correlation in colorectal malignancies 57-62

Adil S. A. K, Sharath Kumar H. K, Chaithra M. S, Bharathi M

Cytological diagnosis and management of Bacille-Calmette-Guerin (BCG) induced lymphadenitis in infants 63-66

Devyani Pendharkar, Mohammad Jaseem Hassan, Sabina Khan, Shaan Khetrapal, Nehal Ahmad, Sujata Jetley

A cross sectional study of clinical and aetiological profile of pancytopenia at a tertiary care hospital in Bhopal 67-74

Nitin Rohira, Farah Jalaly Meenai

Clinicopathological and immunohistochemical profile of poorly differentiated neoplasms of

stomach and intestine 75-79

T. Rajeswari, V. Rajalakshmi

A profile of endometrioid adenocarcinoma of uterus in a tertiary centre 80-83

Sumangala. G, Premalatha T.S, Kiran Abhijit Kulkarni, Geeta Acharya, Vishakha C Bidkar

Study of cytomorphological spectrum of tuberculous lymphadenitis and correlation with AFB positivity 84-89

Nitika Vashisht, Urmi S. Chakravarty Vartak, Shailesh Vartak

Evaluation of e-cadherin expression in gastric cancer as a prognostic marker 90-97

Sridevi C, Pavitra K, Jijiyabai

Assessment of clinicopathologic features of patients with cutaneous leishmaniasis: A tertiary care centre study 98-101

Anand Nagalikar, Rashmi Chandragouda Meti

A study of hematological parameters and their correlation with thyroid hormone status in non-pregnant women of childbearing age 102-106

Archana Shetty, Vijaya C

A study of coagulation profile in diseases of liver: At tertiary care center hospital 107-111

Tarun Kotadiya, Varsha Khant, Bhavesh Prajapati

Prevalence of various cancers in a rural setting in India -Karaikal 112-117

R. Thiripurasundari

Clinico-pathological evaluation of non-neoplastic and neoplastic skin lesions: A study of 100 cases 118-122

Gireesh V. Achalkar

Utility of evaluation of P53 and BRCA1 in invasive breast cancers: An immunohistochemical study 123-127

Priyadarshini Dehuri, Srikant Kanungo

Diagnostic efficacy of imprint cytology and frozen section of breast lesions 128-136

Chaithra H, Subhashish Das

Histopathological spectrum of pediatric supratentorial brain tumors in a tertiary care hospital 137-140

Swathi Chilukuri, Ramesh Teegala, Sai Bandarupalli, Asha Thota, Anjana Priyanka Aluri

Age and gender wise distribution of cases presenting with cervical lymphadenopathy: A retrospective study 141-145

Pragati Awasthi, Tina Rai, G.S Rai, Upasana Uniya, Reetesh Gurjar

CML presenting synchronously with squamous cell carcinoma of cervix: A case report 146-147

Amit Pandey, Arun Kumar Yadav, Mansi Barthwal, Disha Tiwari, Rajeev Gupta

Orbital aspergillosis masquerading as lymphoma diagnosed by cytology - A case report 148-150

Amita K, Amita Kumari, Vijay Shankar S, Sanjay M

A rare case of oropharyngeal angiomyolipoma 151-154

Kanica Chaudhary, Veena Ramaswamy, Kinjal Majumdar, Rachana Prasad,

Vishal Rao

Calcinosis cutis in a background of chronic viral infection: Report of 2 cases: Diagnosed by fine needle aspiration cytology 155-157

Kaneeka Bhatnagar, Pavneet Kaur, Vikram Narang, Harpreet Kaur

A rare case of intrauterine lipoma: A masterful masquerade 158-160

Varun Bajaj, KC Singh, Rony Chakravarty

A rare case of nodular hidradenoma in inguinal region with cytohistological correlation: A case report 161-163

Varun Kumar, Sujata Raychaudhuri, Kanika Singh, Sheetal G. Gole

Inflammatory myofibroblastic tumour of bladder: A case report 164-166

H.R. Chandrasekhar, Sunita Nyamagoudar, Seema Bijjaragi

Advertisement

