

Indian Journal of Pathology and Oncology

Volume - 5, Issue - 3, Year - 2018 (www.ijpo.co.in)

Indian Journal of Pathology and Oncology (IJPO) open access, peer-reviewed quarterly journal publishing since 2014 and is published under auspices of the Innovative Education and Scientific Research Foundation (IESRF), aim to uplift researchers, scholars, academicians, and professionals in all academic and scientific disciplines. IESRF is dedicated to the transfer of technology and research by publishing scientific journals, research content, providing professional's membership, and conducting conferences, seminars, and award programs.

With the aim more...

Call for paper

We cordially invite faculty, researchers, and scholars to submission of your valuable contribution to our Upcoming issues. It is a double-blind, peer-review, and Open Access (OA) journal and accepts manuscripts as research papers, review articles, case reports, short communication, etc.

Manuscript Submission Guidelines

To submit your manuscript, first-time users click the Register button from the submission portal. If you are already a registered user, log in as an author and post your manuscript for further peer-review process. Manuscripts submitted for consideration and inclusion in upcoming issues must follow https://www.ijpo.co.in/info/author and be submitted by 2025-02-06.

Submit Manuscript

Advertisement

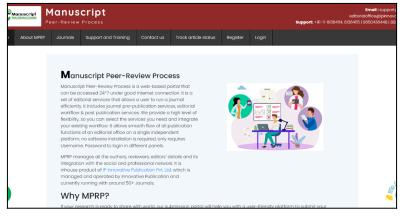

CONTENTS

Original Article:

Clinicpathological study of ovarian tumors: A 5 year study 360-365

Shivaji D. Birare, Apurva R. Dale

Non-invasive pre-natal testing vs amniocentesis and karyotyping: A David vs Goliath story 366-369

Varun Bajaj, Rony Chakravarty, Yaduvir Singh, Shankar Ganesh, Avnish Kumar

Early renal biopsy in acute renal failure - Expect the unexpected 370-374

Prashant G Mankar, Sunil Deshpande

Study of fine needle aspiration cytology of palpable head and neck lesions in tertiary care centre 375-381

Jadhav D. S, Barge A. K, Valand A. G

Tuberculosis as a co-morbidity finding in medicolegal autopsies 382-384

Dina Mary .M, Arasi Rajesh, Suresh Durai J

A study on histopathological changes in placenta in pre-eclampsia/eclampsia: A case-control study in tertiary care centre, western India 385-390

CR Gore, Aditi Pandey, Abhinav Shetty, Ruby Rao, Sourabh Paranjape

Null:

Clinico-hematological evaluation of pancytopenic adults in a tertiary care institution 391-397

Charusheela R. Gore, P. R. Bardapurkar, Sourabh Paranjape, Shreya Patel, Kunjal Karia

Original Article:

Histomorphological study of mucosal changes in gall bladder in a tertiary care centre 398-404

Ranjan Agrawal, Ankita Srivastava, Nitesh Mohan, Anjana Arya, Jagdamba Sharan, Arun Singh

Renal pathology in maternal deaths: An autopsy study 405-410

Shruti Chandrakar, Anitha Padmanabhan

A retrospective study of coagulation parametres in patients of pregnancy induced hypertension 411-414

Akash C. Chhabra, Navinkumar R. Patel

Immunohistochemistry in breast carcinoma 415-417

Gireesh V. Achalkar

Comparison of immunofluorescence assay (IF) with ELISA in detection of antinuclear antibodies 418-420

Ashish Tayde, Chetna Agrawal, A. T. Deshmukh

Intraoperative frozen section consultation- an audit in a tertiary care hospital 421-428

A. Sathish Selvakumar, V. Rajalakshmi, K. Meenakshi Sundaram

Spectrum of histopathological changes in fibroadenoma of breast 429-434

Jehan Nizam Ansari, Archana Chirag Buch, Aditi Pandey, Ruby Rao, Ayesha Siddique

Pathological variations of lung masses 435-440

Neha Kakria, Yadvir Garg

Study of p53 gene over expression as a prognostic marker in squamous cell carcinoma of the oral cavity 441-445

Ruchee Khandelwal, Rohit Sharma, Deepti Agarwal, Aakriti Baijal

Seroprevalence of hepatitis E virus among blood donors in tertiary care center of north Gujarat 446-449

Nimisha Shethwala, Amar Shah, Venu Shah

Malignant pleural effusions with unknown primary sites: A 6 years cytological study 450-453 Akashdeep Singh, Shikha Aggarwal, Neena Sood, Pavneet Kaur Selhi, Aminder Singh

Histopathological study of neoplastic lesions of large intestine -A five year experience 454-457 Aneeta Singh Malhotra, Archana Gupta, Sheikh Mahvesh, Anam Khurshied, Urvashi Andotra

A retrospective study of microalbuminuria in patients of diabetes and hypertension 458-462 Harshid L. Patel, Vandana N. Patel

Histopathologic spectrum of adrenal lesions 463-469

Saritha Karre, Amrutha Gorva, Chandrakumar Shanmugam, V. D. Praveen Kumar Gorrela, Satyanarayana Vee

Evaluation and comparative analysis of minimal formalin containing compound fixatives 470-476 S. Muthuselvi, J. Suresh Durai, Johnsy Merla, K. Shantaraman

Clinico-histomorphological spectrum of abnormal uterine bleeding 477-483

Ramesh B.H, Rajeshwari .K

Frozen section as a guide in intra operative decision making in management of adnexal mass lesions 484-486

Subbiah S, G. Gopu, Sujay Susikar, Prinith Siga Fells

Diagnostic significance of various cytomorphological features and their quantification for the diagnosis of papillary carcinoma thyroid on fine needle aspiration cytology 487-493

Chetna Sharma, Babu Jacinth, Vijayakumar Harivanzan

Study of effect of exchange transfusion in pre-term and term infants: A prospective study 494-497Alaka Sahu, Deepak Kumar Dasmohapatra, Kailash Chandra Agrawal

Value of bronchial wash and brush cytology in addition to histology in the diagnosis of lung cancer 498-504

Ruchee Khandelwal, Deepti Agarwal, Surbhi Bansal

Analysis of metastatic bone disease in a tertiary care centre 505-508

Subalakshmi .B, B. Nellaiyappan, J. Thanka

Case Report:

Proliferative fasciitis, a rare pseudosarcoma 509-511

Ajitha Porkodi KV, Thanka Johnson, Rajendiran Swaminathan, Susruthan

Muralitharan, Lawrence D Cruze

Mucinous tubular and spindle cell carcinoma kidney with sarcomatoid and rhabdoid differentiation- A rare entity 512-515

 $Fadiya\ Zainudeen,\ Umasankar\ .P,\ Lakshmi\ Priya\ .U,\ Jayalakshmy\ P\ S,\ Asiq$ Sideeque

Oncocytic lipoadenoma of parotid gland with sebaceous differentiation 516-517

Vadlamudi Swathi, HR. Chandrasekhar

Advertisement

