

Indian Journal of Pathology and Oncology

Volume - 5, Issue - 2, Year - 2018 (www.ijpo.co.in)

Indian Journal of Pathology and Oncology (IJPO) open access, peer-reviewed quarterly journal publishing since 2014 and is published under auspices of the Innovative Education and Scientific Research Foundation (IESRF), aim to uplift researchers, scholars, academicians, and professionals in all academic and scientific disciplines. IESRF is dedicated to the transfer of technology and research by publishing scientific journals, research content, providing professional's membership, and conducting conferences, seminars, and award programs.

With the aim more...

Call for paper

We cordially invite faculty, researchers, and scholars to submission of your valuable contribution to our Upcoming issues. It is a double-blind, peer-review, and Open Access (OA) journal and accepts manuscripts as research papers, review articles, case reports, short communication, etc.

Manuscript Submission Guidelines

To submit your manuscript, first-time users click the Register button from the submission portal. If you are already a registered user, log in as an author and post your manuscript for further peer-review process. Manuscripts submitted for consideration and inclusion in upcoming issues must follow https://www.ijpo.co.in/info/author and be submitted by 2025-02-06.

Submit Manuscript

Advertisement

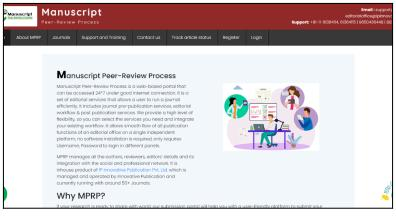

CONTENTS

Original Article:

Immunohistochemical expression of Ki-67 in gall bladder carcinoma 173-177

Ankit Ojha1, Tanu Agrawal, Shubhanshu Gupta, Pragati Singh, Arushi Agarwal

Placental pathology in low birth weight babies a prospective observational study 178-183

Chaithra R Jadhav, Banushree C Srinivasamurthy, Ramchandra V Bhat, Vinita Agrawal, Harendra Kumar

Fine needle aspiration cytology: A diagostic tool in evaluation of lymphadenopathy in paediatric age 184-188

Komal Sawaimul, M. Banyameen Iqbal, Vijayalaxmi Sawaimul, Tusar Kambale

Fine needle aspiration cytology of thyroid lesions and classification as per the bethesda system 189-194

Radhika Puri, Roopak Aggawal, Priyanka Chadda, Satish Sharma, Jyoti Mishra

Prospective study of apoptotic index and mitotic index as a predictor of response to radiation in subjects of squamous cell carcinoma of uterine cervix treated by radical radiotherapy 195-201 Gorijavolu Durgaprasad

Space occupying lesions of central nervous system: A radiological-histopathological correlation study 202-207

Sunila, Kumarguru. B.N., T S Vasan, Manjunath. G.V.

Clinicopathological study of basal cell carcinoma over a period of nine years- from Uttar Pradesh 208-211

Shweta Grover, Rani Bansal

Study of serological prevalence of transfusion transmissible infections among blood donors in a tertiary care hospital in North India 212-215

Anita Omhare, Neetu Purwar, Sanjeev K Singh, Ujma Rana

Efficacy of cell block immunocytochemistry in the diagnostic workup of non hodgkin lymphoma-experience from a tertiary care hospital in North India 216-220

Pradyumn Singh, Anurag Gupta, Namrata P Awasthi, Ashish Singhal, Gaurav Gupta

Diagnostic discrepancies in fine needle aspiration diagnosis of parotid gland lesions in a resource limited hilly region 221-229

Binay Kumar, Usha Joshi, Bhawana Pant, Deepa Arya

Vitamin B12 deficiency, its prevalence and haematological manifestations - A study in a tertiary care hospital 230-236

Jenita Christiana Samson, Umamaheswari Karuppanan, Hemalatha

Ganesan, Sudha Velusamy, Priya Thangara

A cross sectional study of the reasons for deferral of voluntary blood donors at a district blood bank attached to a medical college hospital in southern Karnataka 237-241

K L Shoba, P Subhas Babu

Histomorphological spectrum of colonic biopsies: A two year study 242-248

Ch. Geetha, M. Pavani, Shailaja Prabhala, A.K. Deshpande

Phyllodes tumor of the breast- Cytohistological study 249-253

Sweety Goyal, Kamna Gupta, Alok Mohan, Anupam Varshney, Veena K. Sharma

Spectrum of breast lesions and cyto- histopathological correlation - A retrospective study in a teaching institution in North Malabar 254-261

Amritha Malini. G, Mary Nandini Singh, K.A. Aisabi

Abnormal uterine bleeding: role of sonography and histopathology in endometrial study with emphasis on the organic causes 262-268

M. Supriya, Atiya Begum

Morphological patterns of FNAC of lymph nodes 269-272

Sidhaling Reddy, Vinay Kumar .R, Anirudha V .Kushtagi, Hemavathi Reddey, Kazi Wajid Husain

Spectrum of gallbladder diseases- a comparative study in North Vs South Indian population 273-276

Harendra Kumar, Garima Dundy, Hema Kini, Avani Tiwari, Minakshi Bhardwaj

Utility of fine needle aspiration cytology (FNAC) in the diagnosis of soft tissue tumors and tumor like lesions 277-282

Anitha Padmanabhan, Sonali Rajesh Saraf, Vandita Singh, Nikita Anil Patel

Histopathological spectrum of cystic ovarian mass- A one year study 283-285

Bharti Devi Thaker, Deepa Hans

Assessment of the quality of fresh frozen plasma and refrozen thawed fresh frozen plasma â€" A prospective study at a tertiary care teaching hospital in Chennai 286-289

D. Umesh, Arumugam P

Study of semen quality by SQA (QwikCheck Gold) 290-293

Ranjana Hawaldar, Sadhna Sodani

Estimation of impedance platelet count and mean platelet volume in cases of severe microcytosis $\hat{a} \in \text{``A prospective study } 294\text{-}297$

Archana Gupta, Swati Gupta, Aneeta Singh, Arvind Khajuria

Histopathological spectrum of thyroid lesions 298-301

Ayesha Fatima, Rashmi A. Tolnur, B. V Patil, V. D. Dombale

Evaluation of histomorphological findings and malignancies in postmenopausal bleeding 302-307

M. Pavani, Ch. Geetha, L. Peter Ericson, Ashok Kumar Deshpande

Ewing sarcoma of proximal tibial epiphysis: An unusual presentation with review of literature 308-313

Ruchi Sinha, Iffat Jamal, Amar Kumar, Anup Kumar

Morphometrical analysis of the spectrum of small round cell tumors in a tertiary care centre 314-317

Lawrence $D\hat{a} \in \mathbb{T}^m$ Cruze, Susruthan M, G Barathi, Leena D Joseph, Suresh Varadarajan, Sandhya Sundaram

Correlation of microvessel density with tumor type, tumor size, histological grade and lymph node status of breast carcinoma 318-325

V. Vijayasree, S. V Ramana, R.S. Ashok Kumar, Ranveer Singh, Dr. Sandhya Anil

Histopathological spectrum of lesions in women with postmenopausal bleeding 326-331

Vidya Vasudev, Geetha S, Rejani K., Bharthi. M

Clinicopathological correlation of ovarian tumors in a tertiary care hospital 332-337

Sudha V., Volga Harikrishnan, Sridevi. M, Padma Priya

Histopathological spectrum of cervical lesions- Our institute experience 338-340

Mandakini Patel, Mala Jain, Ravi Lotlikar

Post-donation variations in various hematological parameters, serum ferritin and Hba1c level in diabetic and non-diabetic donors: A study report 341-344

Chhita Ranjan Prasad, Deepak Kumar Dasmohapatra, Anuradha Panda, Kailash Agrawal

Case Report:

Intracystic papillary carcinoma of breast- A rare disease entity in males 345-348

Afnan Gul, Sandhyalakshmi B.N, Srinivasa Murthy V

Extranodal primary non hodgkin lymphoma of breast: Multimodal approach to diagnosis 349-351

Nandkumar V. Dravid, Nikhil U. Ningurkar, Dhiraj B. Nikumbh, Arundhati S. Gadre

Apocrine hidrocystoma arising from a nevus sebaceous: A case report 352-353

Smita Masamatti, Vijaya. C.

A rare clinical presentation of urinary bladder carcinoma: A case report 354-356

Rekha N Patil, Sandhya Poflee, Waman Raut

Lipoma digits: Commonest tumour â€" Uncommonest sites: Report of 2 cases 357-359

Ranjan Agrawal, Miti Gupta, Jagdamba Sharan, Parbodh Kumar

Advertisement

