

Indian Journal of Pathology and Oncology

Volume - 4, Issue - 4, Year - 2017 (www.ijpo.co.in)

Indian Journal of Pathology and Oncology (IJPO) open access, peer-reviewed quarterly journal publishing since 2014 and is published under auspices of the Innovative Education and Scientific Research Foundation (IESRF), aim to uplift researchers, scholars, academicians, and professionals in all academic and scientific disciplines. IESRF is dedicated to the transfer of technology and research by publishing scientific journals, research content, providing professional's membership, and conducting conferences, seminars, and award programs.

With the aim more...

Call for paper

We cordially invite faculty, researchers, and scholars to submission of your valuable contribution to our Upcoming issues. It is a double-blind, peer-review, and Open Access (OA) journal and accepts manuscripts as research papers, review articles, case reports, short communication, etc.

Manuscript Submission Guidelines

To submit your manuscript, first-time users click the Register button from the submission portal. If you are already a registered user, log in as an author and post your manuscript for further peer-review process. Manuscripts submitted for consideration and inclusion in upcoming issues must follow https://www.ijpo.co.in/info/author and be submitted by 2025-02-06.

Submit Manuscript

Advertisement

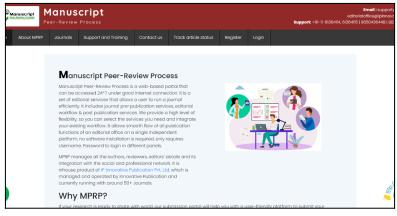

CONTENTS

Editorial:

Editorial 482

Ranjan Agrawal

Original Article:

Impact of head and neck intensity modulated radiation therapy on CT numbers of primary and nodal Gross tumour volume 483-488

Athiyamaan MS, Hasib AG, Sridhar CH, Sudhir Prabhu

A study on the histomorphological correlation of renal tumors using Fuhrman grading and TNM Staging 489-494

K. Suresh, K. Florence Nightingale, V. Vydehi, K. Shilpa

Histopathological analysis of chronic gastritis and correlation of pathological features with helicobacter pylori 495-500

C. Jayanthi, Lavanya M, G. Rajesh Kumar, SP Arun Kumar

A study of whole blood donor deferrals in the blood bank of a rural medical college in India 501-506

Dipakkumar R. Prajapati, BH Parmar

Urinary Bladder Tumors: A comparative histopathological study in patients less than 40 years and more than 40 years 507-510

Manika Kundra, Hemapant

Ocular caruncular lesions: A clinicopathological study 511-516

Chandrashekhar TN, Sateesh Chavan S

Diagnostic efficacy endometrial aspiration cytology in gynecological pathology 517-522

K. Shashikala, Gandhi N, Akansha Shukla, Ashwini Rathore

Determinants of blood donation in undergraduate Medical Students in Uttar Pradesh, India 523-528

Suparna Dubey, Abhimanyu

Histomorphological patterns of thyroid lesions: A study from a Tertiary Care Teaching Hospital of Dr BR Ambedkar Medical College 529-532

Anushree CN, Reshma Devani, HT Jayaprakash

Platelet size in stroke: A study in a tertiary hospital 533-535

Deepak Das, Chumila Thinley Bhutia, Rachna Lamichaney, Bhawana Chettri

Patterns of semen analysis in male partners of infertile couples at a tertiary care hospital 536-539 Chitturi Ramya, IV Renuka, P. Premalatha, K. Madhavi

Role of oxidative stress and antioxidant levels in tubercular, reactive and metastatic lymphadenopathy - A comparative study 540-545

Parineeta B. Magdum, Manisha A. Atram, Nitin Gangane

Diagnostic utility of fine needle aspiration cytology in paediatric lesions 546-550

Savita M. Sonawane, Sheela L. Gaikwad, Rutuja U. Londhe

Neoplastic diseases of the gallbladder- a 5 year study 551-554

Hema M, Savithri Ravindra

Mast cell profile in appendicitis 555-559

G. Patil Anuradha, AM Anita, Saini Kr. Seemant, S. Pratima

Histopathological study of tonsillectomy specimen in a Tertiary Care Hospital 560-563

SAK Adil, Sharath Kumar HK, Srijana Rao SP, Smriti Gupta

Clinical Significance of CD34 & CD10 Expression in Pediatric Acute Lymphoblastic Leukemia 564-569

Amritha Malini G, Rajeevan K, Ajith Kumar VT, Sathi PP, Aravindan KP

Comparative Immunohistochemical Analysis of Ki -67 in a Spectrum of Pediatric Solid Tumours 570-574

GA Vasugi, Sandhya Sundaram, Lawrence Dâ ℓ^m cruze, Aruna Rajendran, Julius Xavier Scott

Histopathological pattern of pediatric renal disease $\hat{a} \in \text{``our experience at Kamineni Hospitals,}$ Hyderabad 575-579

E. Jayashankar, P. Shailaja, PN Jikki, T. Ramamurti, AK Deshpande

A diversity of central nervous system tumours at a tertiary care centre-a one year prospective study 580-585

G. Vahini, K. Shilpa Madhuri, BA Ramakrishna, Sumakaza, K. Rammurthy

Frequency and distribution of ABO and Rh Blood Group Antigens in Healthy Blood Donors at the Blood Bank of a Tertiary Care Hospital in Gandhinagar, Gujarat, India 586-590

Rupali Patil, Vandana Patel, Minesh B. Gandhi

P53 Expression in oral squamous cell carcinoma as a predictor of high grade malignancy and regional metastasis $\hat{a} \in \text{``}$ an experience from a tertiary care hospital 591-594

Jasmeet Kaur, Rahul Mannan, Mridu Manjari, Tejinder Singh Bhasin, Sonam Sharma

Clinicopathological study of synovial biopsies at tertiary care hospital and its diagnostic utility 595-599

Maithili Mandar Kulkarni, Siddhi Gaurish Sinai Khandeparkar, Avinash R. Joshi, Sukhada R. Patil, Pra

Study of tumours of uterus and cervix with special emphasis on endometrial stromal sarcoma 600-603

Neerja Shah, Nisha Raval, Jayesh Josh3, Ashok Agnihotri

Study of transrectal ultrasound guided biopsies of prostate in correlation with serum prostate specific antigen level 604-610

Padmaja Korti, Shailaja Prabhala, E. Jayashankar, Ashok Kumar Deshpande

A study of histologic follow-up of thyroid fine needle aspirates reported in The Bethesda system of reporting thyroid cytopathology: A two year experience in a teaching hospital 611-617

Reshma G. Kini, Zeeshanali Fazalbhouy, Astrid Lovita Miranda, Crysle S Saldanha

Testicular touch imprint: reinforcing its role in male infertility 618-621

Sandhya V, Malur PR

Clinicopathological study of neoplastic and non-neoplastic lesions of prostate- two years study 622-628

SD Birare, SK Mahule, KT Dalve, NR Patil, NV Naigaonkar

Incidence of KRAS mutations in colorectal carcinomas in a tertiary care centre 629-631 Shreya AS

A clinico-hematological study of pancytopenia: An experience of a tertiary care teaching hospital, Jammu, India 632-637

Neha Sharma, Puneet K. Bhatia, KK Kaul, Sonam Sharma, Manisha Sharma

Histopathological spectrum of appendicectomy specimens - A prospective study 638-642 *R. Sujatha, Anushree CN, Neha Singh*

Non hematological malignancies in Punjab: an institution based cancer registry data 643-646 Pavneet Kaur Selhi, Vikram Narang, Jyotinder Pal Singh, Neena Sood, Harpreet Kaur

Case Report:

Solitary fibrous tumour (previously termed hemangiopericytoma) tongue $\hat{a} \in \text{``arare case report } 647-649$

Mithila Bisht, Ranjan Agrawal, Parbodh Kumar, Amit Kumar Rana

Mixed haemangioma ovary: A rare case report 650-652

Ranjan Agrawal, Shweta Agrawal, Parbodh Kumar

Giant axillary schwannoma: diagnosed on FNAC 653-654

Ranjan Agrawal, Nitesh Mohan, Parbodh Kumar

Small cell osteosarcoma of the maxilla 655-657

A. Sathish Selvakumar, V. Rajalakshmi

Embryonal rhabdomyosarcoma in a 1 year old boy misdiagnosed as myxoma in histopathological examination- A case report 658-663

Aparna Dutta, Gayatri Gogoi, Projnan Saikia, Dimpee Lahkar

An autopsy case report on OEIS Complex 664-666

Hadiya Naureen, Ashwini HN

Signet ring cell carcinoma from the stomach presenting as a metastasis to soft tissue 667-669

R. Banukeerthana, Leena D. Joseph, CN Sai Shalini, Ramya R, M. Nikitha

Pure Yolk Sac Tumour of Postpubertal-type- A rare occurrence 670-673

Linda Lamngaiching Changsan, Utpal Dutta, Projnan Saikia, Swagata Dowerah

Advertisement

