

A study on the histomorphological correlation of renal tumors using Fuhrman grading and TNM Staging

K. Suresh¹, K. Florence Nightingale^{2,*}, V. Vydehi³, K. Shilpa⁴

^{1,2}Associate Professor, ³Professor, ⁴PG Student, Dept. of Pathology, Narayana Medical College, Nellore, Andhra Pradesh

***Corresponding Author:**

Email: vali_shaik31@rediffmail.com

Abstract

Renal cell carcinomas are aggressive tumors which are stratified based on Fuhrman grading and TNM staging for prognosis. The total number of cases of renal cell carcinomas used for this study was 40. Clinicomorphological variables were correlated. Clear cell carcinoma accounted for maximum number of lesions. The clinical manifestations included hypertension, flank pain; flank mass but all features were noted only 10 cases. All the cases showed a male preponderance and common age group was 4th to 6th decade. Fuhman Grade and TNM stage can be used as single independent prognostic factors. Clear cell and papillary renal cell carcinomas were low grade tumors with PT1-3 and Fuhman grade I or II. Sarcomatoid and undifferentiated carcinomas were high grade tumors with PT4 and fuhman grade IV. There was no positive correlation between necrosis of the tumor and Fuhman grade, most patients had Fuhman grade I or II. There was no correlation between histologic subtype and necrosis. Size alone is not an independent predictive prognostic factor. Microvessel involvement and peripelvic sinus involvement was seen in sarcomatoid variant. None of the cases in this study showed adrenal involvement.

Keywords: Renal cell carcinoma, Fuhman Grade, TNM stage, Immunohistochemistry

Received: 15th June, 2017

Accepted: 1st August, 2017

Introduction

Renal cell carcinomas are highly aggressive tumours with a wide variety of clinical manifestations, histomorphological features and varied prognosis depending on the grade and stage. Renal cell carcinomas are now considered to be a multifactorial and heterogenous group of disease with multiple gene mutations, deletions and translocations involved.

Many staging systems have been introduced such as TNM staging,⁽¹⁾ Fuhrman Grading,⁽²⁾ AJCC staging,⁽³⁾ ISUP grading,⁽⁴⁾ as there is no single independent comprehensive staging system for prognostic identification.

The histologic subtypes of RCCs, according to the 2004 World Health Organization (WHO) classification, include clear cell, papillary, chromophobe, collecting duct and unclassified.⁽⁵⁾ The mean age at presentation is often between 40-60 yrs, with males being more commonly affected than females. Often show evidence of minimal residual disease after one year.

However, few prognostic factors including tumor-node-metastasis (TNM) stage, Fuhrman's grade and tumor size are undisputed prognostic factors for RCC.⁽⁶⁾

The TNM classification system stratifies patients according to anatomic factors such as size, local extent of the primary tumor, involvement of locoregional lymph nodes, multifocality, bilaterality and the presence of distant metastases.^(7,8)

The Fuhrman grading system is based on assessment of the uniformity of nuclear size, nuclear

shape and nucleolar prominence.⁽²⁾ The Fuhrman grading system has been found to correlate to metastasis with grade 1 tumours having a statistically significant lower metastases rate compared to those with grade 2 to 4.⁽²⁾ A three tiered system has been shown to be an independent predictor of survival.^(9,10)

Renal cell carcinomas morphological features will be correlated with Fuhrman grading and TNM staging.

Materials and Method

The current study carried out department of pathology, Narayana Medical College & Hospital, Nellore, AP. The exclusion criteria was to exclude Wilm's tumour, Renal cell adenoma and metastatic tumours to the kidney.

All renal cell carcinomas were taken for this study. Formalin fixed gross pathological specimens of 40 renal cell carcinomas were studied. The method of fixation is as for routine histopathologic specimen and no special fixative was used.

4 microns sections were taken from these paraffin embedded tissue blocks. Histological sections stained with Haematoxylin & Eosin were used.

Gross photographs were taken. Histologic subtype categorised and Fuhman grading was done. TNM staging was done for cases with available status. Pathologic staging for metastasis for most of them was not possible.

Table 1: Fuhrman Grading⁽²⁾

Grade	Nuclear size	Nuclear shape	Chromatin	nucleoli
1	<10microns	round	Dense	inconspicuous
2	15 microns	round	Finely granular	Small, not visible
3	20 microns	Round, oval	Coarsely granular	prominent
4	>20microns	Pleomorphic, lobated	Open, hyperchromatic	macronucleoli

Results

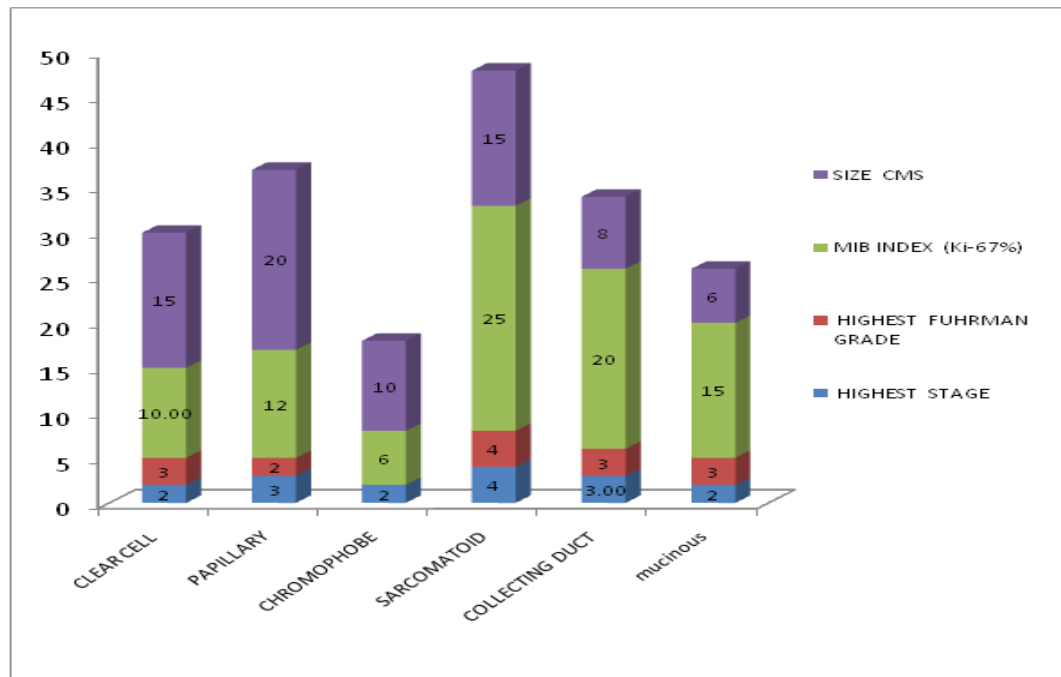

**Fig. 1: Types of RCC**

Clear cell and papillary tumours are of lower grade with low to moderate MIB index.

There are 25 Cases with Lymph node involvement in Clear cell variant. Abdominal mass in 20%, Flank pain in 33% and hematuria in 40% were expressed as specific symptoms. Hypertension in 53%, Paraneoplastic symptoms in 3%, Cachexia in 13%, polycythemia in 10% were expressed as non-specific symptoms.

Fuhrman grading of the cases: Clear cell and papillary RCC were of predominantly Fuhrman grade 1 and 2. Fuhrman grade does not apply for Chromophobe RCC. Mucinous, spindle and unclassified type have Fuhrman grade 3 and 4.

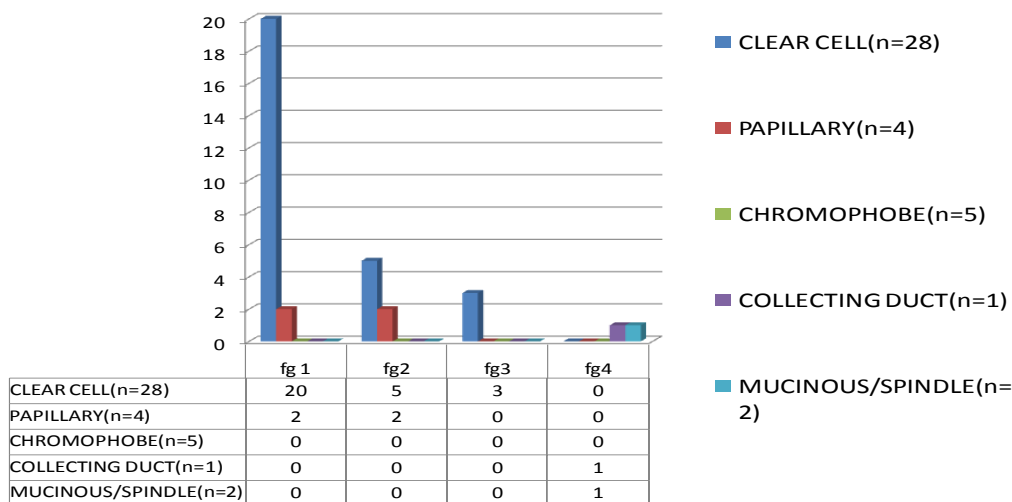

Fig. 2: Distribution of RCC types

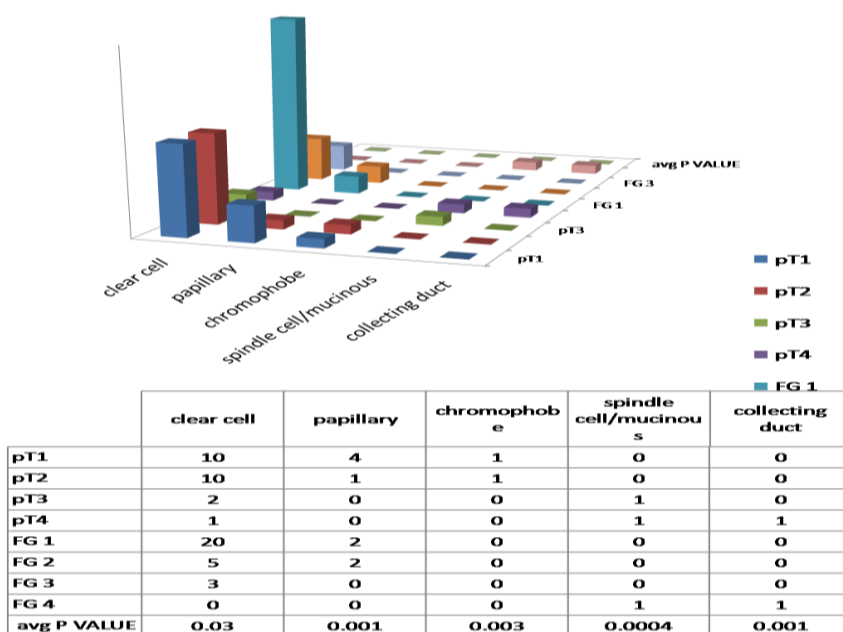

Fig. 3: Comparison in relation to p value, histological subtype and fuhrman grading

Table 2: The correlation of age, renal vessel and capsular involvement in renal cell carcinomas

Tumour type	Adrenal involvement	Renal vessel involvement (cms)	Gross Capsular Involvement (cms)	Age (mean)
Clear cell	no	0.3 cm in 3 cases None in 25 cases	0.6 cm in 16 cases None in 12 cases	45 yrs
Papillary	no	0.8 cm in 2 cases None in 2 cases	0.4 cms in 2 cases None in 2 case	50 yrs
Chromophobe	no	None in 5 cases	None in 5 cases	40 yrs
Sarcomatoid/mucinous	no	2 cms in one case	0.7cms in the same case	60 yrs
Collecting duct	no	1.5 cms in one case	0.8 cms in the same case	50 yrs

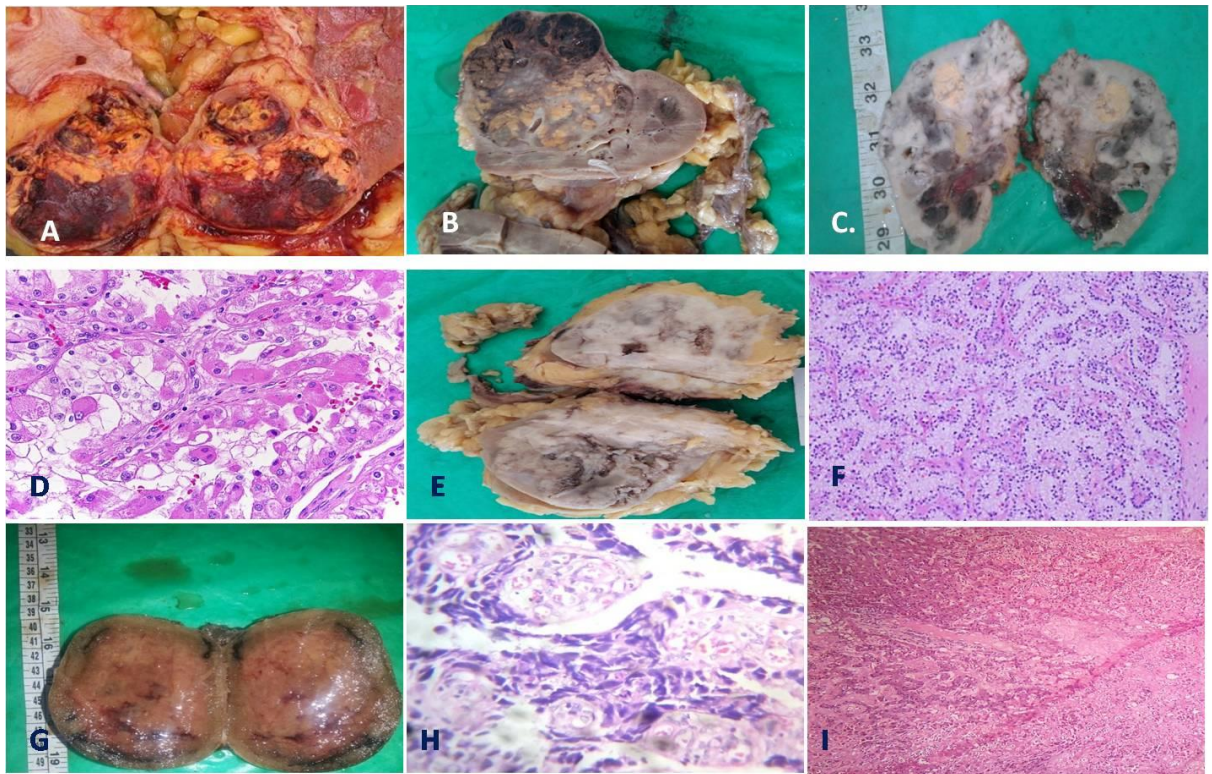

Fig. 4. A. Yellow tan appearance of CCRCC; B. CCRCC. Grey brown tumor tissue with patchy yellow areas; C. CCRCC, oncocytic variant Grossly hemorrhagic foci; D. Clear cells and oncocytic tumor cells (H & E x400); E. Tubulocystic papillary variant Grossly cystic and solid areas F. Tubular formations, papillary foci (H & E x400) G. Chromophobe carcinoma with papillary differentiation. H. Collecting duct carcinoma, I. Chromophobe carcinoma

Discussion

Grossly, most renal cell carcinomas are well delineated and centered on the cortex. Extension to the renal pelvis occurs only late in the course of the disease. In most of these cases there is evidence of polyclonality, suggesting an independent origin. Hemorrhage, necrosis, calcification, and cystic change result in a variegated appearance.⁽¹¹⁾ Cortical cysts composed of a thick fibrous (often partially calcified) capsule and containing a grumous, yellow, necrotic material represent, in most cases, necrotic renal cell carcinomas.⁽¹²⁾ The stroma of renal cell carcinoma is nondescript. A lymphocytic infiltrate is present.

Papillary renal cell carcinoma comprises about 10% of all renal cell carcinomas.^(13,14) Microscopically, complex papillary formations are seen, often accompanied by prominent stromal infiltration by neutrophils or foamy macrophages. Psammoma bodies can be seen. The type 1 tumors are accompanied by foamy macrophages and psammoma bodies and are immunoreactive for keratin 7 and MUC1.⁽¹⁵⁾ They also have different cytogenetic abnormalities but their clinical outcome is similar.⁽¹⁶⁻¹⁹⁾

Although papillary renal cell carcinoma is currently regarded as a distinct subtype, there are solid variants, variants similar to collecting duct

carcinoma⁽²⁰⁾ and variants in which the papillae are lined by oncocytes.

Chromophobe renal cell carcinoma is a well circumscribed, solitary, with a homogeneous gray to brown cut surface devoid of hemorrhage or necrosis,⁽²¹⁾ with a characteristic nesting arrangement of the cells, sometimes associated with adenomatous patterns of growth. The tumor cells have sharply defined borders and abundant cytoplasm. The latter has a pale, acidophilic quality, and there is often a clear perinuclear region. These vesicles stain for Hales colloidal iron, indicating the presence of acidic mucins. Calcification is present in nearly half of the cases.⁽²²⁾ Patients with the Birt-Hogg-Dubé syndrome may develop chromophobe renal cell carcinoma and hybrid chromophobe-oncocytic neoplasms.^(23,24)

Sarcomatoid renal cell carcinoma makes up about 1% of all renal tumors in adults. It is largely composed of spindle and/or pleomorphic tumor giant cells, and its appearance may simulate malignant fibrous histiocytoma, fibrosarcoma or angiosarcoma. The nuclear grade is usually high.^(25,26)

In clear Cell Carcinomas, the cells are large, the appearance of the cytoplasm ranging from optically clear, with sharply outlined boundaries ('vegetable cells'), to deeply granular forms.⁽²⁷⁾ The clear cell appearance of the tumor cells results from the

accumulation of glycogen and also of fat, which can be easily demonstrated with PAS and oil red O stains. Cytoplasmic mucin is absent. Tubular, papillary, and cystic formations may be present.

Collecting duct carcinoma constitutes 1–2% of all renal cell carcinomas. It arises from or differentiates toward collecting (Bellini) ducts.⁽²⁸⁾ The behavior of collecting duct carcinoma is generally very aggressive, many of the patients having distant metastases at the time of presentation.⁽²⁹⁾

Tubulocystic carcinoma is a type of renal cell carcinoma with features resembling those of collecting duct carcinoma. Grossly, its appearance has been described as spongy and 'bubble wrap' type.⁽³⁰⁾

Mucinous tubular and spindle cell carcinoma (MTSCC) is a newly described type of low-grade renal cell carcinoma. Microscopically, the tumor is composed of large eosinophilic spindle cells separated by a myxoidstroma containing intracellular droplets and surrounded by a component of elongated tubules and papillae covered by bland-looking cuboidal cells.⁽³¹⁾

Cases containing scanty mucin can be misdiagnosed, the presence of a spindle cell component being an important clue for their correct identification. Focal neuroendocrine features have been occasionally found.

Renal medullary carcinoma is centered in the medulla and microscopically exhibits a reticular, yolk sac-like or adenoid cystic appearance, often with poorly differentiated areas in a desmoplasticstroma margined by lymphocytes.⁽³²⁾

Renal cell carcinoma with rhabdoid features tumor is quite different from the sarcomatoid renal cell carcinomas. It contains a high-grade component of rhabdoid tumor cells. Like rhabdoid tumors elsewhere, it behaves in a very aggressive fashion.⁽³³⁾

Most of the initial cases were reported in young people.⁽⁵⁸⁾ Papillary structures may be prominent, and the tumor cells can be clear or have a markedly granular eosinophilic cytoplasm.⁽³⁴⁾

The Fuhrman system was the most frequently used grading system in RCC but should not be applied for chromophobe RCC. Furthermore, the Fuhrman system has not been validated for most of the new subtypes of renal carcinoma.

For these reasons, the four-tiered WHO/ISUP grading system is recommended by the WHO. For grade 1–3 tumours, the system defines tumour grade based on nucleolar prominence. Grade 4 is defined by the presence of pronounced nuclear pleomorphism, tumour giant cells, and/or rhabdoid and/or sarcomatoid differentiation.⁽³⁵⁾

This grading system has been validated for ccRCC and papillary RCC. The VHL tumour suppressor protein pVHL functions as a tumour suppressor via HIF-dependent regulation in most ccRCC. 3 out of 5 researchers, including our study, confirm that Fuhrman Grading can be used as a single independent prognostic

predictor for renal cell carcinomas. As once the renal veins and Gerota's fascia are involved then the tumour grade is 4 and pT is 4, then size has no bearing anymore. Involvement of the renal vein, lymph nodes and capsule decreases the positive prognosis for the patient as it increases the grade and stage of the tumour.⁽³⁶⁾ Oncocytic papillary RCC is temporarily categorised as type 2 PRCC.⁽³⁷⁾

The stage, grade, age and calendar year of diagnosis are all important for prognosis. Familial cases are usually bilateral with younger age at presentation with a poor prognosis. Sporadic cases have unilaterality with older age at presentation.⁽³⁸⁾ This study shows that Fuhrman grade and TNM stage must be correlated with other clinicopathological variables. Renal vessel, Gerota's fascia and lymph node involvement correlates directly with Fuhrman grade. Tobacco smoking has been a well established factor in the causation of RCC. It is an independent prognostic factor in for RCC. Fuhrman system is one of the criteria to determine nucleus diameter.

Conclusion

In the present study, 40 renal cell carcinomas were studied and the clinicomorphological variables were correlated with grading system. The cases of clear cell carcinoma were maximum in number, 28 cases out of 40 cases. 37 were unilateral and 3 were bilateral. FG and TNM staging can be used as single independent prognostic factors. Clear cell and papillary renal cell carcinomas were low grade tumours with pT1-3 and FG I, II. Sarcomatoid and undifferentiated carcinomas were high grade tumours with pT4 and FG IV. There was a strong correlation between pT and Fuhrman grade. There was no positive correlation between necrosis of the tumour and Fuhrman grade, most patients had FG 1 and 2. There was no positive correlation between histological subtype and necrosis. Microvessel involvement and peripelvic sinus involvement was seen in sarcomatoid variant.

References

1. Guinan P, Sobin LH, Algaba F, Badellino F, Kameyama S, MacLennan G, Novick A. Tnm staging of renal cell carcinoma. *Cancer*. 1997;80:992-993.
2. Fuhrman SA, Lasky LC, Limas C. Prognostic significance of morphologic parameters in renal cell carcinoma. *The American journal of surgical pathology*. 1982;6:655-664.
3. Martínez-Salamanca JI, Huang WC, Millán I, Bertini R, Bianco FJ, Carballido JA, Ciancio G, Hernández C, Herranz F, Haferkamp A. Prognostic impact of the 2009 uicc/ajcc tnm staging system for renal cell carcinoma with venous extension. *European urology*. 2011;59:120-127.
4. Epstein JI, Allsbrook Jr WC, Amin MB, Egevad LL, Committee IG. The 2005 international society of urological pathology (isup) consensus conference on gleason grading of prostatic carcinoma. *The American journal of surgical pathology*. 2005;29:1228-1242.
5. Lopez-Beltran A, Scarpelli M, Montironi R, Kirkali Z. 2004 who classification of the renal tumors of the adults. *European urology*. 2006;49:798-805.

6. Gospodarowicz MK, Miller D, Groome PA, Greene FL, Logan PA, Sobin LH. The process for continuous improvement of the tnm classification. *Cancer*. 2004;100:1-5.
7. Tsui K-H, Shvarts O, Smith RB, FIGLIN R, de KERNION JB, BELLDEGRUN A. Renal cell carcinoma: Prognostic significance of incidentally detected tumors. *The Journal of urology*. 2000;163:426-430.
8. Elson PJ, Witte RS, Trump DL. Prognostic factors for survival in patients with recurrent or metastatic renal cell carcinoma. *Cancer research*. 1988;48:7310-7313.
9. Ficarra V, Martignoni G, Maffei N, Brunelli M, Novara G, Zanolla L, Pea M, Artibani W. Original and reviewed nuclear grading according to the fuhrman system. *Cancer*. 2005;103:68-75.
10. Hong SK, Jeong CW, Park JH, Kim HS, Kwak C, Choe G, Kim HH, Lee SE. Application of simplified fuhrman grading system in clear-cell renal cell carcinoma. *BJU international*. 2011;107:409-415.
11. Kefeli M, Yildiz L, Aydin O, Kandemir B, Yilmaz AF. Chromophobe renal cell carcinoma with osseous metaplasia containing fatty bone marrow element: A case report. *Pathology-Research and Practice*. 2007;203:749-752.
12. Lanigan D, Conroy R, Barry-Walsh C, Loftus B, Royston D, Leader M. A comparative analysis of grading systems in renal adenocarcinoma. *Histopathology*. 1994;24:473-476.
13. Prasad SR, Humphrey PA, Catena JR, Narra VR, Srigley JR, Cortez AD, Dalrymple NC, Chintapalli KN. Common and uncommon histologic subtypes of renal cell carcinoma: Imaging spectrum with pathologic correlation 1. *Radiographics*. 2006;26:1795-1806.
14. Amin MB, Corless CL, Renshaw AA, Tickoo SK, Kubus J, Schultz DS. Papillary (chromophil) renal cell carcinoma: Histomorphologic characteristics and evaluation of conventional pathologic prognostic parameters in 62 cases. *The American journal of surgical pathology*. 1997;21:621-635.
15. Delahunt B, Eble JN. Papillary renal cell carcinoma: A clinicopathologic and immunohistochemical study of 105 tumors. *Modern pathology: an official journal of the United States and Canadian Academy of Pathology, Inc*. 1997;10:537-544.
16. Renshaw AA, Zhang H, Corless CL, Fletcher JA, Pins MR. Solid variants of papillary (chromophil) renal cell carcinoma: Clinicopathologic and genetic features. *The American journal of surgical pathology*. 1997;21:1203-1209.
17. Störkel S, Eble JN, Adlakha K, Amin M, Blute ML, Bostwick DG, Darson M, Delahunt B, Iczkowski K. Classification of renal cell carcinoma. *Cancer*. 1997;80:987-989.
18. Delahunt B, Eble JN, McCredie MRE, Bethwaite PB, Stewart JH, Bilous AM. Morphologic typing of papillary renal cell carcinoma: Comparison of growth kinetics and patient survival in 66 cases. *Human pathology*. 2001;32:590-595.
19. Granter SR, Perez-Atayde AR, Renshaw AA. Cytologic analysis of papillary renal cell carcinoma. *Cancer cytopathology*. 1998;84:303-308.
20. Onishi T, Ohishi Y, Goto H, Suzuki M, Miyazawa Y. Papillary renal cell carcinoma: Clinicopathological characteristics and evaluation of prognosis in 42 patients. *BJU international*. 1999;83:937-943.
21. Truong LD, Ro JY, Goldfarb RA, Shen SS. *Kidney*. Springer; 2009.
22. Antic T, Taxy JB. *Renal neoplasms: An integrative approach to cytopathologic diagnosis*. Springer Science & Business Media; 2014.
23. Linehan WM, Pinto PA, Bratslavsky G, Pfaffenroth E, Merino M, Vocke CD, Toro JR, Bottaro D, Neckers L, Schmidt LS. Hereditary kidney cancer. *Cancer*. 2009;115:2252-2261.
24. Reese E, Sluzevich J, Kluijdt I, Teertstra HJ, De Jong D, Horenblas S, Ryu J. Birt-hogg-dubé syndrome. 2009.
25. Ro JY, Ayala AG, Sella A, Samuels ML, Swanson DA. Sarcomatoid renal cell carcinoma: Clinicopathologic. A study of 42 cases. *Cancer*. 1987;59:516-526.
26. Cheville JC, Lohse CM, Zincke H, Weaver AL, Leibovich BC, Frank I, Blute ML. Sarcomatoid renal cell carcinoma: An examination of underlying histologic subtype and an analysis of associations with patient outcome. *The American journal of surgical pathology*. 2004;28:435-441.
27. Escudier B, Eisen T, Stadler WM, Szczylik C, Oudard S, Siebels M, Negrier S, Chevreau C, Solska E, Desai AA. Sorafenib in advanced clear-cell renal-cell carcinoma. *New England Journal of Medicine*. 2007;356:125-134.
28. Srigley JR, Eble JN. Collecting duct carcinoma of kidney.15:54-67.
29. Kennedy SM, Merino MJ, Linehan WM, Roberts JR, Robertson CN, Neumann RD. Collecting duct carcinoma of the kidney. *Human pathology*. 1990;21:449-456.
30. Amin MB, MacLennan GT, Gupta R, Grignon D, Paraf F, Vieillefond A, Paner GP, Stovsky M, Young AN, Srigley JR. Tubulocystic carcinoma of the kidney: Clinicopathologic analysis of 31 cases of a distinctive rare subtype of renal cell carcinoma. *The American journal of surgical pathology*. 2009;33:384-392.
31. Paner GP, Srigley JR, Radhakrishnan A, Cohen C, Skinnider BF, Tickoo SK, Young AN, Amin MB. Immunohistochemical analysis of mucinous tubular and spindle cell carcinoma and papillary renal cell carcinoma of the kidney: Significant immunophenotypic overlap warrants diagnostic caution. *The American journal of surgical pathology*. 2006;30:13-19.
32. Davis Jr CJ, Mostofi FK, Sesterhenn IA. Renal medullary carcinoma the seventh sickle cell nephropathy. *The American journal of surgical pathology*. 1995;19:1-11.
33. Gökden N, Nappi O, Swanson PE, Pfeifer JD, Vollmer RT, Wick MR, Humphrey PA. Renal cell carcinoma with rhabdoid features. *The American journal of surgical pathology*. 2000;24:1329-1338.
34. Rao Q, Williamson SR, Zhang S, Eble JN, Grignon DJ, Wang M, Zhou X-j, Huang W, Tan P-H, MacLennan GT. Tfe3 break-apart fish has a higher sensitivity for xp11. 2 translocation-associated renal cell carcinoma compared with tfe3 or cathepsin k immunohistochemical staining alone: Expanding the morphologic spectrum. *The American journal of surgical pathology*. 2013;37:804-815.
35. Delahunt B, Nacey JN. Renal cell carcinoma ii. Histological indicators of prognosis. *Pathology*. 1987;19:258-263.
36. Hau T, Haaga JR, Aeder MI. Pathophysiology, diagnosis, and treatment of abdominal abscesses. *Current problems in surgery*. 1984;21:8-82.
37. Riazalhosseini Y, Lathrop M. Precision medicine from the renal cancer genome. *Nature Reviews Nephrology*. 2016.
38. Pavlovich CP, Schmidt LS, Phillips JL. The genetic basis of renal cell carcinoma. *Urologic Clinics of North America*. 2003;30:437-454.