

Histopathological patterns of endometrial lesions in patients with abnormal uterine Bleeding in rural area of Western Maharashtra

Swati Bapurao Mune^{1,*}, Abdul Gafoor Karche²

¹Assistant Professor, Dr. VM Govt. Medical College, Solapur, ²Head & Professor, Dept. of Pathology, Ashwini Rural Medical College & Research Center, Solapur, Maharashtra

***Corresponding Author:**

Email: drswati146@rediffmail.com

Abstract

Background: Abnormal uterine bleeding (AUB) is considered one of the most common and challenging problems presenting to the gynecologist. Histopathological examination of endometrial biopsy is gold standard diagnostic tool in evaluation of AUB. Our study is aimed at determining the spectrum of endometrial pathologies in different age group patients presenting with AUB at our hospital which caters largely to women living in rural area.

Methods: This was a retrospective study done on patients presenting with AUB over the period Jan 2013- Dec.2015, in Department of Pathology, Ashwini rural medical college and research centre, Kumbhari, Tq. South Solapur, in Western Maharashtra(India). The histopathological findings of AUB were categorized into functional and organic causes. A detailed histological study was carried out and the findings were noted. A statistical analysis between age of presentation and a specific endometrial cause was done using chi-square test.

Results: The most common age group presenting with AUB was 41- 50 yrs (42%). Mean age for women presented with AUB was 44.2 years. The commonest pattern in these patients was normal cyclical endometrium (33.9%): Proliferative and secretory phase. The commonest pathology was endometrial hyperplasia (22.2%). Other causes identified were disordered proliferative endometrium(13.7%), atrophic endometrium(13.2%), benign endometrial polyp(8%), deficient secretory phase(3.3%), chronic endometritis(2.4%), and endometrial carcinoma(2.3%). It has been observed that, there was highly significant association between age group and histopathological diagnosis ($p<0.01$).

Conclusions: Histopathological examination of endometrium is gold standard diagnostic tool in evaluation of AUB and there is an age specific association of endometrial lesions.

Keywords: Abnormal uterine bleeding (AUB); dysfunctional uterine bleeding (DUB); Endometrial hyperplasia

Introduction

AUB is defined as a bleeding pattern that differs in frequency, duration and amount from a pattern observed during a normal menstrual cycle or after menopause¹. It is considered one of the most common and challenging problems presenting to the gynecologist. It contributes to about one-third of all outpatients coming to gynaecology OPD^{2,3}. Heavy bleeding may affect a woman's health both medically and socially, causing problems such as iron deficiency in the developed world and of chronic illness in the developing world⁴. AUB includes both dysfunctional uterine bleeding (DUB) and bleeding from structural causes like fibroids, polyps, pregnancy complications and endometrial carcinoma⁵. DUB is defined as AUB without a demonstrable organic cause⁶. In most instances DUB is due to the occurrence of an anovulatory cycle⁷. It can be diagnosed after exclusion of structural, iatrogenic, medications, psychological and systemic disorders by various diagnostic techniques⁸. Histopathological examination of endometrial biopsies is gold standard diagnostic tool in evaluation of AUB and a specific diagnosis helps to plan the therapy for successful, resourceful management of AUB, where hysterectomy is not the answer, it is the interplay of hormones⁹.

Our study is aimed at determining the spectrum of endometrial pathologies in patients of different age group presenting with AUB at our hospital which caters largely to women living in rural area.

Materials and Methods

Source of data: This was a retrospective study done on patients presenting with AUB over the period Jan 2013- Dec. 2015, in Department of Pathology, Ashwini rural medical college and research centre, Kumbhari, Tq. South Solapur, in Western Maharashtra (India).

Inclusion criteria: Women presented with AUB in all age group.

Exclusion criteria: Patients with bleeding due to leiomyomas, cervical pathology, pregnancy related complications, and hemostatic disorders were excluded from the study.

Methods of collection of data: Total number of cases studied was 212 cases by applying inclusion and exclusion criteria. Ethical clearance was taken by ethical committee for this study. Endometrial specimens were obtained by either endometrial curetting or hysterectomy and fixed in 10% formalin. The specimens were processed routinely and stained with Haematoxylin and Eosin (H&E) stain. The histopathological findings of AUB were categorized into functional and organic causes. The functional

causes of AUB included in this study were normal cyclical endometrium (proliferative and secretory phases) and other abnormal changes in the endometrium like atrophic endometrium, disordered proliferative endometrium, deficient secretory phase and irregular shedding. Organic intrauterine lesions which were the cause of AUB in this study include chronic endometritis, endometrial hyperplasia, benign endometrial polyp, endometrial carcinoma and endometrial stromal nodule. A detailed histological study was carried out and the findings were noted. Descriptive statistics such as mean, SD and percentage was used. A statistical analysis between age and specific endometrial causes was done using chi - square test and p value <0.05 were considered as statistically significant.

Results

The age of patient ranged from 23-76 years. Mean age of women presented with AUB in our study was 44.2 years. Maximum number of patients 89 (42%) were in the age group 41-50 years, followed by 79 patients (37.2%) in age group of 31-40 years. Distribution of cases according to age group is shown in Table 1.

Table 1: Distribution of cases according to age group

Age group (Years)	No. of patients	Percentage
21-30	8	3.8
31-40	79	37.2
41-50	89	42
>50	36	17
Total	212	100

Data on the clinical presentation was not available for all cases. Out of 212 cases of AUB, the details of pattern of bleeding were available in only 185 patients. The predominant pattern of bleeding was menorrhagia 88 patients (47.6%) as shown in (Graph 1).

Graph 1: Distribution of cases according to complaints



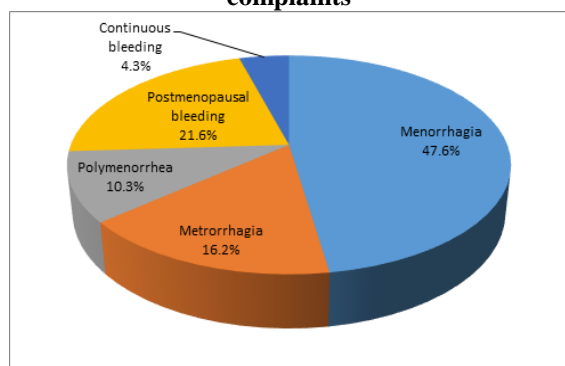

The specimen obtained for histopathological examination, 119 samples (56.1%) obtained from

hysterectomy specimen and rest 93 samples (43.9%) were obtained from endometrial curettage.

A total of 212 patients presented with AUB were analyzed. Out of 212 patients, 137 (64.6%) were due to functional causes as no organic pathology was found, while 75 (35.4%) cases showed definite endometrial pathology (Table 2). Out of 137 functional causes of AUB, proliferative endometrium 59 (43%) was most common pattern. Out of 75 organic causes, endometrial hyperplasia 47(62.7%) was most common.

Table 2: Distribution of cases of AUB according to cause

Cause of AUB	No. of patients (n=212)	Percentage
Functional Cause	137	64.6%
Organic cause	75	35.4%

Histopathological examination revealed various patterns in AUB as illustrated (Table 3). Normal cyclical pattern: proliferative and secretory phases (Fig. 1 & 2) were the most common and seen in 72 (33.9%) patients. Endometrial hyperplasia and disordered proliferative endometrium were the next common histological patterns seen in 47 (22.2%) and 29 (13.7%) cases, respectively. Out of the 47 cases of endometrial hyperplasia, 33 cases of simple hyperplasia without atypia (Fig. 3), 3 cases of simple hyperplasia with atypia, 10 cases of complex hyperplasia without atypia (Fig. 4) and a single case of complex hyperplasia with atypia (Fig. 5). Atrophic endometrium (Fig. 6) was seen in 28 (13.2%) cases, endometrial polyp (Fig. 7) 17 (8%) cases and endometrial carcinoma 5 (2.3%) cases. Out of 5 cases of endometrial carcinoma, 4 cases were well differentiated endometrioid adenocarcinoma (Fig. 8) and one was moderately differentiated endometrioid adenocarcinoma (Fig.9). One of the cases was of well differentiated endometrioid adenocarcinoma showing squamous metaplasia (Fig. 10). In our study, only one case of endometrial stromal nodule (0.5%) (Fig. 11) was found.

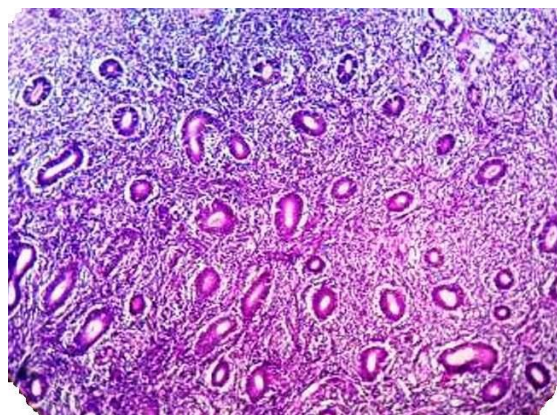

Fig. 1: Proliferative phase with round to tubular glands lined by low columnar epithelium surrounded by cellular stroma (H&E, 10X)



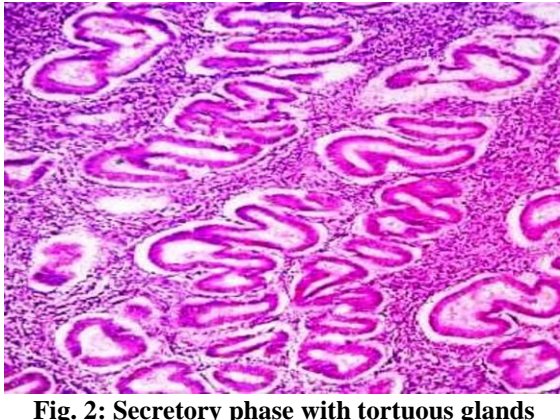

Fig. 2: Secretory phase with tortuous glands showing supranuclear vacuolations and secretions within glands (H&E, 10X)

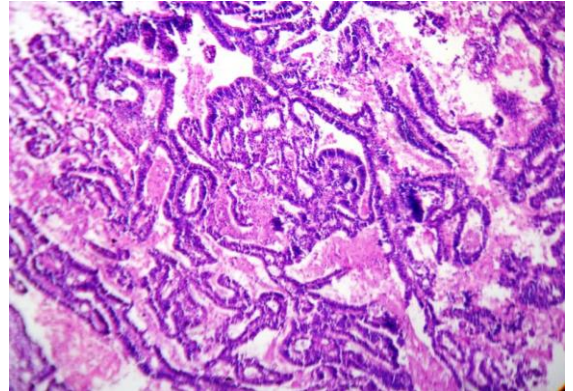

Fig. 5: Complex hyperplasia with atypia showing complex architecture with branching, angulations of endometrial glands with nuclear atypia (H&E,4X)

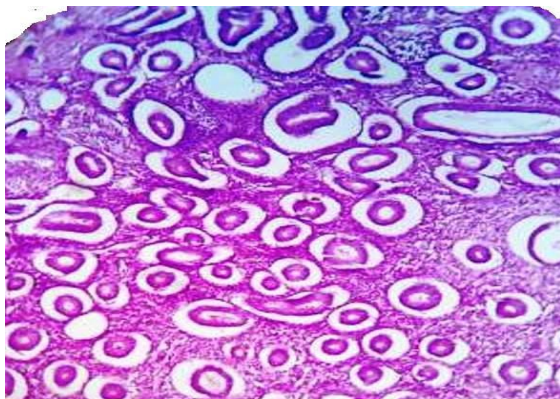

Fig. 3: Simple hyperplasia without atypia show glandular crowding and cystic glandular dilatation (H&E,10X)

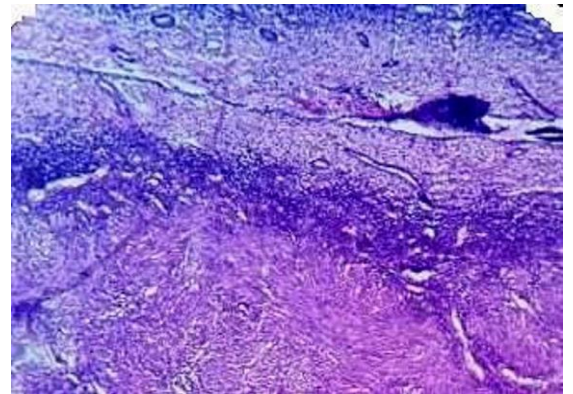

Fig. 6: Atrophic Endometrium showing very few glands against compact stroma (H&E,4X)

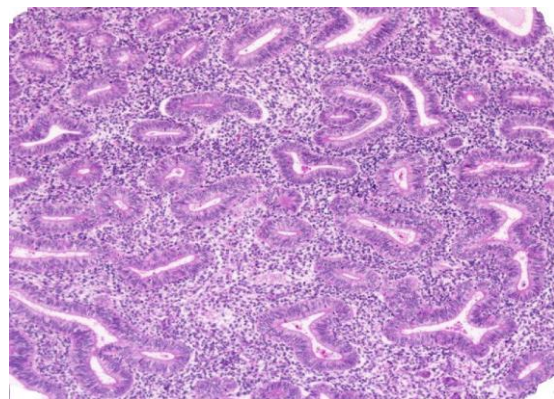

Fig. 4: Complex hyperplasia without atypia showing increase in the number and size of endometrial glands, branching and angulations of endometrial glands without nuclear atypia. (H&E,10X)

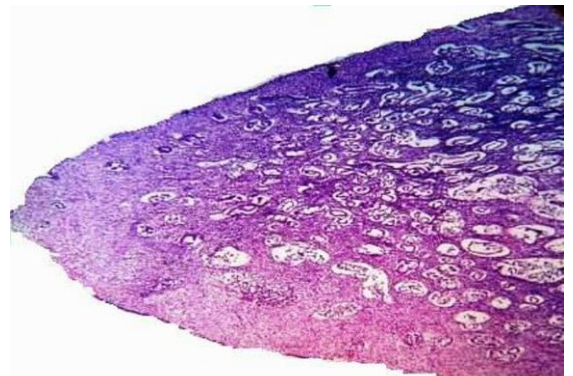

Fig. 7: Endometrial polyp with varying sizes glands with fibrovascular stroma (H & E, 4X)

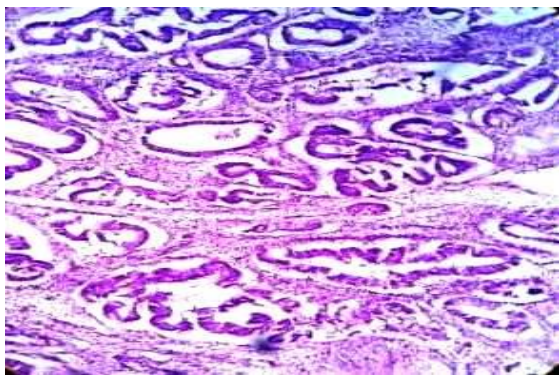

Fig. 8: Well differentiated endometrioid adenocarcinoma, showing overcrowding of glands with nuclear atypia (H&E, 10X)

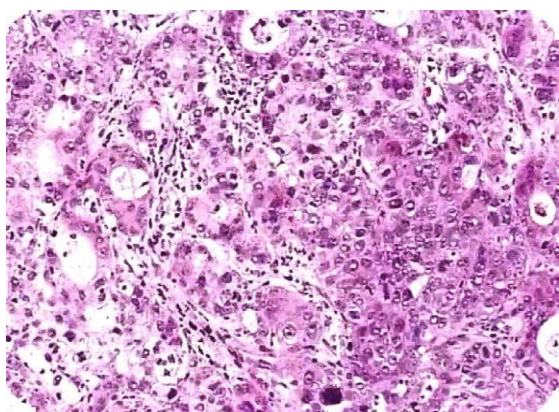

Fig. 9: Moderately differentiated endometrioid adenocarcinoma, showing well-formed glands mixed with solid sheets of malignant cells with nuclear atypia (H&E, 40X)

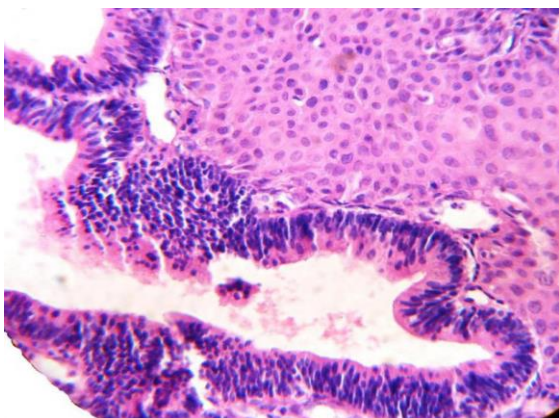

Fig. 10: Well differentiated endometrioid adenocarcinoma with benign squamous metaplasia (H & E, 40X)

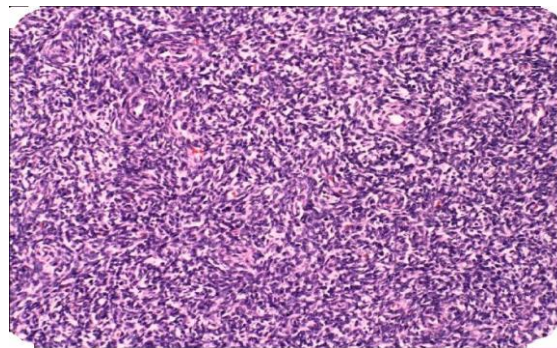

Fig. 11: Endometrial Stromal nodule with small, uniform cells with oval nuclei and scanty cytoplasm in sheets and focally arranged concentrically around spiral arterioles (H&E, 10X)

Table 3: Distribution of cases of AUB according to histological pattern

Histological diagnosis	Total no. of cases (n=212)	Percentage
Proliferative phase	59	27.8
Secretory phase	13	6.1
Atrophic	28	13.2
Disordered proliferative endometrium	29	13.7
Deficient secretory phase	7	3.3
Chronic Endometritis	5	2.4
Endometrial polyp	17	8
Simple hyperplasia without atypia	33	15.6
Simple hyperplasia with atypia	3	1.4
Complex hyperplasia without atypia	10	4.7
Complex hyperplasia with atypia	1	0.5
Endometrial carcinoma	5	2.3
Endometrial stromal nodule	1	0.5
Irregular shedding	1	0.5
Total	212	100

In this study, there was highly significant association between age group and histopathological diagnosis ($p < 0.01$). Proliferative and secretory pattern was predominantly found in 35 (59.3%) and 13 (69.2%) patients respectively in age group of 31-40 years. Disordered proliferative endometrium 17 (58.6%), Endometrial hyperplasia 20 (42.5%), endometrial polyp 8 (47.1%) were common in 41-50 years age group. Atrophic endometrium and endometrial carcinoma were predominantly seen in >50 years age group.

Distribution of cases as per age group was illustrated in (Table 4).

Table 4: Histopathological patterns according to age group (n=212)

Histological diagnosis	Age group (years)				Total
	21-30	31-40	41-50	>50	
Proliferative Phase	6 (10.2%)	35(59.3%)	18(30.5%)	-	59
Secretory Phase	-	9 (69.2%)	4(30.8%)	-	13
Atrophic	-	1(3.6)	13 (46.4%)	14 (50%)	28
Disordered proliferative endometrium	-	6 (20.7%)	17 (58.6%)	6 (20.7%)	29
Deficient secretory phase	-	3 (42.9%)	4 (57.1%)	-	7
Chronic endometritis	-	1 (20%)	2 (40%)	2 (40%)	5
Endometrial polyp	1 (5.9%)	4 (23.5%)	8 (47.1%)	4 (23.5%)	17
Simple hyperplasia without atypia	1 (3%)	13(39.4%)	15 (45.5%)	4 (12.1%)	33
Simple hyperplasia with atypia	-	3 (100%)	-	-	3
Complex hyperplasia without atypia	-	3(30%)	5 (50%)	2 (20%)	10
Complex hyperplasia with atypia	-	-	-	1 (100%)	1
Endometrial carcinoma	-	-	2(40%)	3(60%)	5
Endometrial stromal nodule	-	-	1(100%)	-	1
Irregular shedding	-	1(100%)	-	-	1
Total	8	79	89	36	212

X^2 value= 90.76, df = 36, $p < 0.01$

Discussion

Endometrium is mirror of hormonal status in women. Histological variation can be seen in endometrium according to age of women, phase of menstrual cycle and any another specific pathology¹⁰. In normal cycles, menstrual shedding is followed by endometrial proliferation under estrogenic stimulation. During this phase, the endometrial glands grow and become tortuous¹¹. The secretory activity in the second half of the menstrual cycle is characterized by endothelial proliferation, thickening of the wall and coiling, forming the spiral arterioles on the ninth postovulatory day^{11,12}. AUB is the most common & perplexing problem in women of all age groups.

In our study, the most common age group presenting with AUB was 41-50 years. Similar observations were also made by S. Vaidya et al¹³, Agrawal et al¹⁴, Doraiswami et al¹⁵, Jairajpuri ZS et al¹⁶. An increased number of cases in this age group could be due to the fact that as menopause approaches, decreased number of ovarian follicles and their

increased resistance to gonadotrophic stimulation, results in low level of oestrogen which cannot keep the normal endometrium growing¹⁷. The mean age of women presented with AUB in our study was 44.2years, which was comparable to 43 years by S. Vaidya et al¹³ & 41 years by Agrawal et al¹⁴.

Commonest bleeding pattern in our study were found to be menorrhagia 47.6%, followed by metrorrhagia 16.2%. Ara and Roohi¹⁸, observed results comprising menorrhagia 49.06%, metrorrhagia 39.13%. Muzaffar et al¹⁹ comprising menorrhagia 51.9% and metrorrhagia 35.4%.

Incidence of functional cause of AUB in our study was 64.6% which was comparable to Ara & Roohi¹⁸ 62.1%, Muzaffar et al¹⁹ 61%, Abdullah LS²⁰ 61.5%. Incidence of organic cause of AUB in our study was 35.4% which was higher than data published by S. Vaidya et al¹³ 19%.

Histopathological evaluation of endometrial biopsies and curettage revealed various patterns ranging from physiological to pathological lesions of the

endometrium. In the present study, the most common pattern was normal cyclical endometrium: Proliferative (27.8%) and secretory (6.1%), total amounting to 33.9%. The incidence of 27.8% of proliferative endometrium compares with that of 26.23% by Bhatta S et al²¹, 24.9% by Jairajpuri ZS et al¹⁶, while higher incidence of 38.1% by Rupal Shah et al²² and 33% by Riaz S et al²³. Bleeding in proliferative phase is due to anovulatory cycle, due to progressive rise of estrogen to comparatively high level, which is followed by sudden fall in estrogen due to feedback inhibition of pituitary or of FSH secretion and bleeding results²⁴. Proliferative pattern was predominantly found in 31-40 years of age group, similar to A. Khare et al²⁵.

In the present study secretory phase was found in 6.1% cases. The incidence was lower when compared with results of other study^{16,24,26}. Bleeding in secretory phase is due to ovulatory dysfunctional uterine bleeding, is explained by inability of corpus luteum to synthesize adequate amount of progesterone, although it remains active throughout the entire period of 12-14 days²⁴.

Disordered proliferative endometrium which is an exaggeration of the normal proliferative phase without significant increase in the overall ratio of glands to stroma. It lies at one end of the spectrum of proliferative lesions of the endometrium and carcinoma at the other end with intervening stages of hyperplasias¹⁵. These are frequent findings on pathologic examination of endometrial biopsy samples in perimenopausal and postmenopausal women and indicate anovulatory cycles²⁷. In this study, 29 (13.7%) cases were diagnosed, while in the literature, its incidence varies from 5.7% to 20.54%^{15,16,20}. Similar to other studies^{15,20}, it was more common in the 41-50 years of age group.

Endometrial hyperplasia, an important cause of AUB, is defined as an increased proliferation of the endometrial glands relative to the stroma, resulting in an increased gland-to-stroma ratio. Endometrial hyperplasia deserves special attention because of its relationship with endometrial carcinoma. Endometrial Hyperplasia was classified according to World Health Organization (WHO), originally proposed by Kurman & Norris, into simple and complex on the basis of architecture and each was further subdivided into typical and atypical, based on cytology²⁸. Only 1% of simple hyperplasia and 3% of complex hyperplasia without cytological atypia progresses to carcinoma where as 8% of simple hyperplasia and 29% of complex hyperplasia with cytological atypia do so. Hence reporting of endometrial hyperplasia into typical and atypical types has its prognostic and therapeutic implications with atypical type have increased incidence of progression to malignancy²⁹. Complex hyperplasia with atypia has considerable morphologic overlap with well-differentiated endometrioid adenocarcinoma, and an accurate distinction between

complex hyperplasia with atypia and cancer may not be possible. The mere presence of hyperplasia is not basis for hysterectomy. Most of cases of endometrial hyperplasia are treated by hormonal therapy and avoiding hysterectomy.

Unopposed exposure of the endometrium to estrogen leads to endometrial hyperplasia, which was second common cause of AUB in our study and observed in 22.2% of cases. Literature reports quite variable incidence of endometrial hyperplasia. Silander³⁰ found it to be 6.66%. Vaidya et al¹³ and Khan et al²⁶ report it as 10.9% and 12.6% respectively in their studies. A rather high incidence of 25.5% was reported by Shilpa M.D¹¹. Similar to other studies^{13,16,21,27} observed that endometrial hyperplasia was the most frequent result in women aged 41-50 years, probably due to exposure to unopposed estrogen.

Prolonged oestrogen stimulation also results in formation of endometrial polyp²². The incidence of benign endometrial polyps was 8% in this study which was similar to Silander³⁰ 6.66%. The higher incidence was found in Parmar J et al⁹ 10.78% & Doraswami S. et al¹⁵ 11.2%. In our study, higher incidence of 47.1% was seen in 41-50 years age group; similar to other study^{15,16}. Lower incidence of the endometrial polyps in the younger age group may be attributed to a possible spontaneous regression mechanism, which is characteristic of the cycling endometrium in reproductive age group¹⁵.

Atrophic endometrium was observed in 28 (13.2%) cases of AUB, was comparable to 12% by Acharya et al³¹. Others report it as 1% by Khan et al²⁶ and 1.1% by Jairajpuri ZS et al¹⁶. Post-menopausal bleeding is frequently associated with an atrophic endometrium. The exact cause is not known. It is postulated that as a consequence of prolonged absence of any exogenous or endogenous estrogenic stimulation resulting in thin atrophic endometrium susceptible to minor injury and may be responsible for post-menopausal bleeding even in the absence of identifiable lesion²¹.

In our study endometrial carcinoma was found in 5 (2.3%) patients, Riaz S et al²³ reported 1.0% & Abdullah LS et al²⁰ reported 1.8%. Lower incidences of 0.4% by Khan S, et al²⁶ and 0.47% by Jairajpuri ZS¹⁶ had also been reported in the literature. Likewise, higher incidences of 4.4% and 5.71% have been reported by Doraiswami et al¹⁵ & Bhatta S et al²¹ respectively. As reported in the literature^{15,20,21,25}, endometrial carcinoma was a commonly seen in more than 50 years of age group. Hence histopathological examination of endometrium should be done generously in women presenting with AUB after the age of 40 years to rule out malignant pathology.

In our study, only one case of Endometrial stromal nodule (0.5%) was found. In most of the cases it is impossible to differentiate between endometrial stromal nodule and low grade endometrial sarcoma on the basis of curettage specimens and thus distinction can only be

established on hysterectomy specimen on the basis of vascular and myometrial invasion³². In our case, the tumor is composed of small, uniform cells with oval nuclei and scanty cytoplasm in sheets and focally around arterioles without vascular and myometrial invasion, so it was categorized as endometrial stromal nodule.

Chronic endometritis, diagnosed in 2.4% of cases concurs with the reported incidence of 2.6% by Rupal shah et al²². Majority of them were >40years age group similar to study by Damale et al²⁴. Chronic endometritis, characterized by irregular fibrotic stroma & infiltrate of lymphoplasmacytic cells has been known to follow pregnancy or abortion & may be the result of IUCD or accompanied by mucopurulent cervicitis & PID²³.

The other causes of AUB included in our study were cases of deficient secretory phase 7 (3.3%), while Rupal Shah et al²² observed 5 (1.24%) patients. Irregular shedding was seen in only one case (0.5%) of AUB, while Gulia et al²⁷ reported 0.23%.

Histopathological examination of endometrial biopsies is gold standard diagnostic tool in evaluation of AUB and revealed various patterns ranging from normal endometrium to malignancy. Majority of the patients with AUB presented with normal cyclic endometrium, followed by endometrial hyperplasia and disordered proliferative endometrium. There was an age specific association of endometrial lesions. Normal cyclical proliferative endometrium was predominantly found in 31-40 years age group. Incidence of endometrial hyperplasia, disordered proliferative endometrium & endometrial polyp was high in 41-50 years of age group. The incidence of endometrial carcinoma was high after 50years of age group. These results clearly had shown that histopathological study is mandatory for all cases of AUB so as to rule out preneoplastic or malignant lesions. This simple study of endometrial curettage or biopsy can be of great help to gynecologists to plan therapy of a patient presented with AUB by close follow up of a patient who has precursor lesion or by timely surgical intervention in case of malignant lesions.

References

- Ely JW, Kennedy CM, Clark EC, Bowdler NC. Abnormal Uterine Bleeding: A Management Algorithm. *J Amer Board Fam Med* 2006;19:590-602.
- Awaad JT, Toth TL, Schiff I. Abnormal Uterine Bleeding in the Perimenopause. *Int'l J Fertil Menopausal Stud* 1993;38:261-269.
- Wren BG. Dysfunctional Uterine Bleeding. *Aus Fam Physician* 1998;27:371-377.
- Elizabeth Farrell. Dysfunctional Uterine Bleeding. *Australian Family Physical*, 2004;33(11):906-908.
- Albers JR, Hull SK, Wesley MA. Abnormal uterine bleeding. *Amer Fam Phys* 2004;69:1915-1926.
- Brandon JB, Amy EH, Nicholas CL, Harold EF, Edward EW. *The John Hopkin's Manual of Gynecology and Obstetrics* 2002; 2nd ed. Philadelphia: Lippincott Williams & Williams;2004. p. 405-411.
- Crum CP. The female genital tract. In: Robbin's & Cotran Pathologic Basis of Disease. Kumar V, Abbas AK, Fausto N, eds. 7th ed. Philadelphia: Saunders; 2004. p. 1059-1117.
- Morano B, Zarbo R, Puglisi F et al. Dysfunctional uterine bleeding: medical therapies. *Minerva Gincal* 2003;55:241-251.
- Parmar J, Desai D. Study of endometrial pathology in abnormal uterine bleeding. *Int J Reprod Contracept Obstet Gynecol* 2013;2:182-185.
- Shilpa. M.D, Subramanya. Study of Endometrial Pathology in Abnormal Uterine Bleeding. *Int J Sci Research* 2014;3(8):490-492.
- Deligdisch L: Hormonal Pathology of the Endometrium. *Modern Pathology*, 2000;13(3):285-294.
- Mutter GL, Ferenczy A: Anatomy and histology of the uterine corpus. In: Blaustein's pathology of the female genital tract. RJ Kurman (Ed.); 5th Edn.; Springer (India) New Delhi, 2004;pp.383-419.
- S Vaidya, M Lakhey, S Amatya et al. Histopathological pattern of abnormal uterine bleeding in endometrial biopsies. *Nepal Med Coll J* 2013;15(1):74-77.
- Shweta Agrawal, Asha Mathur and Kusum Vaishnav. Histopathological study of endometrium in abnormal uterine bleeding in women of all age groups in western rajasthan (400 cases). *Int J of Basic & Applied Med Sci* 2014;4(3):15-18.
- Doraiswami S, Johnson T, Rao S et al. Study of Endometrial Pathology in Abnormal Uterine Bleeding. *J Obstet Gynecol India* 2011;61:426-430.
- Jairajpuri ZS, Rana S, Jetley S. Atypical uterine bleeding Histopathological audit of endometrium - A study of 638 cases. *Al Ameen J Med Sci* 2013;6(1):21-28.
- Davey DA. Dysfunctional Uterine Bleeding. In: Whitfield CR, ed. Dewhurst's Textbook of Obstetrics and Gynaecology for Postgraduates. Glasgow: Blackwell Science; 1997. p.590-608.
- Ara S and Roohi M. Abnormal uterine bleeding; histopathological diagnosis by conventional dilatation and curettage. *Professional Medical Journal* 2011;18(4):587-591.
- Muzaffar M, Akhtar KA, Yasmin S et al. Menstrual Irregularities with excessive blood loss: a clinicopathological correlation. *J Pak Med Assoc* 2005;55:486-489.
- Abdullah LS, Bondagji NS. Histopathological pattern of endometrial sampling performed for abnormal uterine bleeding. *Bahrain Med Bull* 2011;33(4):1-6.
- Bhatta S, Sinha AK. Histopathological study of endometrium in abnormal uterine bleeding. *J Pathol Nepal* 2012;2:297-300.
- Shah RJ, Dayal A, Kothari SL, Patel SM, Dalal B. Histopathological interpretation of endometrium in abnormal uterine bleeding. *Int J Med Sci Public Health* 2014;3:452-456.
- Riaz S, Ibrar F, Dawood NS, Jabeen A. Endometrial pathology by endometrial curettage in menorrhagia in premenopausal age group. *J Ayub Med Coll Abbottabad* 2010;22(3):161-164.
- Rajshri P. Damle et al, Clinicopathological Spectrum of Endometrial Changes in Peri-menopausal and Post-menopausal Abnormal Uterine Bleeding: A 2 Years Study. *Journal of Clinical and Diagnostic Research*. 2013 Dec, Vol-7(12):2774-2776.
- Khare A, Bansal R, Sharma S et al. Morphological Spectrum of Endometrium in Patients Presenting with

- Dysfunctional Uterine Bleeding. *People's J Scientific Res* 2012;5:13-16.
26. Khan S, Hameed S, Umber A. Histopathological pattern of endometrium on diagnostic d&c in patients with abnormal uterine bleeding. *Annals* 2011;17:166-170.
 27. Sandhya Panjeta Gulia et al. Study of endometrial pathology in cases of abnormal uterine bleeding – A Meta-analysis of 435 cases. *Jour of Med Sc & Tech* 2013;2(3):124-129.
 28. Rosai J. Female reproductive system-uterus-cornua. In: Rosai and Ackerman's *Surgical Pathology*. 10th Edn. Mosby: An Imprint of Elsevier, Missouri, 2012:1487.
 29. TN Yau, WM Pong, WH Li, Mym Chan. Uterus Resected for Complex Atypical Hyperplasia of the Endometrium and Co-existing Endometrial Cancer: Ten-year Experience in a Regional Hospital Hong Kong *J Gynaecol Obstet Midwifery* 2010;10:23-30.
 30. Silander T. Hysteroscopy through a transparent rubber ballon. *Surg Gynecol Obstet* 1962;114:125.
 31. Acharya V, Mehta S, Rander A. Evaluation of dysfunctional uterine bleeding by TVS, hysteroscopy and histopathology. *J Obstet Gynecol India* 2003;53:170-7.
 32. Patricia Baker, Esther Oliva. Endometrial stromal tumors of the uterus: a practical approach using conventional morphology and ancillary techniques. *J Clin Pathol* 2007;60:235-243.