



Original Research Article

Spectrum of morphological changes in lymph nodes of HIV infected patients with lymphadenopathy

Lakshmi Agarwal^{1,*}, Rajeev Saxena¹, Geetha V², Manmohan Agrawal³, Rishab Mathur¹¹Dept. of Pathology, Government Medical College, Kota, Rajasthan, India²Dept. of Pathology, Kasturba Medical College, Manipal, Karnataka, India³Dept. of Oncosurgery, Pushpadi Cancer Care Centre, Kota, Rajasthan, India

ARTICLE INFO

Article history:

Received 01-12-2019

Accepted 30-01-2020

Available online 25-05-2020

Keywords:

Lymph nodes

Reactive changes

Opportunistic infection

Tuberculosis

ABSTRACT

Introduction: Lymphadenopathy is frequent in persons with HIV infection, occurring either as one of the earliest manifestations of infection or as a finding at any time during the course of disease. The evaluation of lymph node morphology has been one approach to diagnosis and in understanding the nature of the immune dysfunction in these conditions.

Aim: To identify the various causes of lymphadenitis and evaluate the various morphologic patterns in HIV positive patients with lymphadenopathy.

Materials and Methods: Total eighty lymph node biopsies were examined. Six lymph nodes were found to be inadequate. The precise history of the patients which included ESR, fever, opportunistic infection, any other complaints, CD4+, CD8+ counts were noted. The different histological changes in the lymph nodes were evaluated. Special stain was used to detect the microorganisms.

Results: Reactive hyperplasia was the most common cause of lymphadenitis. Type B pattern was seen in most of the patients. The type of pattern correlated with the CD4 counts. Tuberculosis was the most common opportunistic infection.

Conclusion: Lymph nodes biopsy is a valuable tool in the evaluation of HIV positive patients to identify the cause of lymphadenopathy.

© 2020 Published by Innovative Publication. This is an open access article under the CC BY-NC-ND license (<https://creativecommons.org/licenses/by/4.0/>)

1. Introduction

Persistent generalized lymphadenopathy (PGL) is one of the earliest recognized clinical symptoms and present in one third of the infected patients of HIV.¹ It was defined as lymphadenopathy of at least 3 months duration involving two or more noncontiguous extra inguinal sites.² Persistent generalized lymphadenopathy occurs in the absence of opportunistic infections and is known as HIV-related lymphadenopathy. In HIV patients the common conditions affecting lymph node are: Reactive changes, Opportunistic infection and Neoplasm.

The evaluation of lymph node morphology has been one approach to diagnosis and in understanding the nature of the immune dysfunction in these conditions

2. Aims

The present study has been undertaken in Human Immunodeficiency Virus (HIV) positive patients to:

1. Evaluate the common presenting features.
2. Correlate the CD4+ counts with the progression of HIV infection and disease outcome, wherever feasible.
3. Emphasize the usefulness of lymph node biopsy in diagnosis, prognosis.
4. Study the histological features of various lesions in the lymph nodes.

* Corresponding author.

E-mail address: drlaxmiagarwal@gmail.com (L. Agarwal).

3. Materials and Methods

This study was conducted in department of Pathology, Government Medical College, Kota, over a period of three years, from January 2013 to December 2016.

Total eighty lymph node biopsies were examined. Six lymph nodes were found to be inadequate. The precise history of the patients which included ESR, fever, opportunistic infection, any other complaints, CD4+, CD8+ counts were noted. The different histological changes in the lymph nodes were evaluated. Special stain was used to detect the microorganisms.

Patients aged less than 14 years and inadequate samples were excluded from the study. The H & E stained sections of 10% formalin fixed lymph nodes tissue were studied. AFB stain is done by using Ziehl-Neelson method if H & E stained slides showed features suggestive of tuberculosis. The histologic findings of HIV positive reactive lymphadenopathy patients are compared with same in immunocompetent patients and the differences are noted.

4. Results

In the present study, reactive hyperplasia was the most common cause of lymphadenitis followed by tuberculosis. The peak age was found to be 25–45yrs with male predominance. The common complaints were pyrexia, weight loss, cough and generalized lymphadenopathy. Cervical lymph nodes were more commonly involved than other groups of nodes. Hepato-splenomegaly was found in 40% of patient. The ESR ranged from 40–140mm/hr and the CD4+ counts varied from 15–618/ μ l. Total 36 lymph nodes showed features of reactive hyperplasia. The various morphological features of reactive nodes were evaluated [Table 1].

Based on the above morphologic features, the lymph node pattern was categorized into three groups namely pattern A, B, C. (Table 2). Type A pattern has hyperplastic irregular follicles with monocytoid B cell hyperplasia. Type B pattern show effacement of follicles, involution of germinal centre and accumulation of hyaline material. There is marked proliferation of endothelial cells, depletion of lymphocytes and accumulation of plasma cells in paracortex. Type C pattern has atrophic or burnt out follicles with fibrosis and hyalinised germinal centres. The vessels are thick.

In the current study, type B pattern was observed in 28 cases (77.8%) whereas type A was seen in 8 cases (22.2%). No cases with Type C pattern were noted.

The histological features of type A and type B pattern were compared (Table 3).

The large follicles and sinus histiocytosis were more commonly seen in type A pattern whereas follicle lysis was seen in 92.8% cases of type B pattern.

CD4 counts were available in 32 cases (88.9%) of reactive lymphadenitis. The mean CD4 cell count of 390/ μ l was seen in type A HIV lymphadenopathy while it was 155.50/ μ l in patients with type B pattern (Table 4).

The various morphological features of reactive hyperplasia in HIV positive patients were compared with non HIV controls (Table 5). For the latter group, 12 cases of lymph nodes with non specific reactive follicular hyperplasia were obtained. The various clinical settings in which these lymph nodes were evaluated are breast carcinoma, colonic carcinoma, cholecystitis and non specific reactive hyperplasia.

Tuberculosis was found to be the most common opportunistic infection. The various morphological features and its correlation with CD4 counts and AFB were evaluated (Tables 6, 7 and 8).

The various morphological features analyzed in cases of tuberculosis included; presence and type of granulomas, neutrophilic microabscess, periadenitis, plasmacytosis and paracortical expansion. In the present study, granulomas were detected in 90.9% of the cases and were the most common and conspicuous feature. Among the 30 cases with granulomas, caseous necrosis was found in 28 (93.3%). Confluent granulomas were more commonly seen than discrete ones. Neutrophilic microabscess with granular debris without coexisting granulomas was found in 11 cases. The bacillary load was found to be higher in this group.

Two cases of Histoplasmosis, Non Hodgkin Lymphoma and atypical mycobacteria were also diagnosed.

5. Discussion

Lymph node biopsies are frequently done in HIV positive patients. In the course of AIDS, a lymph node biopsy may elicit the cause of the lymphadenopathy or provide the etiologic diagnosis of a systemic disease. Tourneau et al have remarked on the importance attached to lymph node biopsy evaluation in HIV individuals in his article. He suggested that the light microscopic features with detail examination are very suggestive of AIDS.⁸

Harry et al explored the histologic features of lymph node biopsy of 79 HIV positive patients and found three histological patterns.⁹

1. Follicular hyperplasia with cytolysis.
2. Follicular involution with hyper vascularity.
3. Combination of the 1 and 2.

Patients with follicular hyperplasia with cytolysis were noted to have better prognosis than other two. So these workers opined that the all histological patterns represent stages of progression in HIV infection. Similar observations were also made by H J C Rashleigh Belcher et al.¹⁰

The most common histopathological changes seen are mainly due to the B-region reactivity. This is expressed by

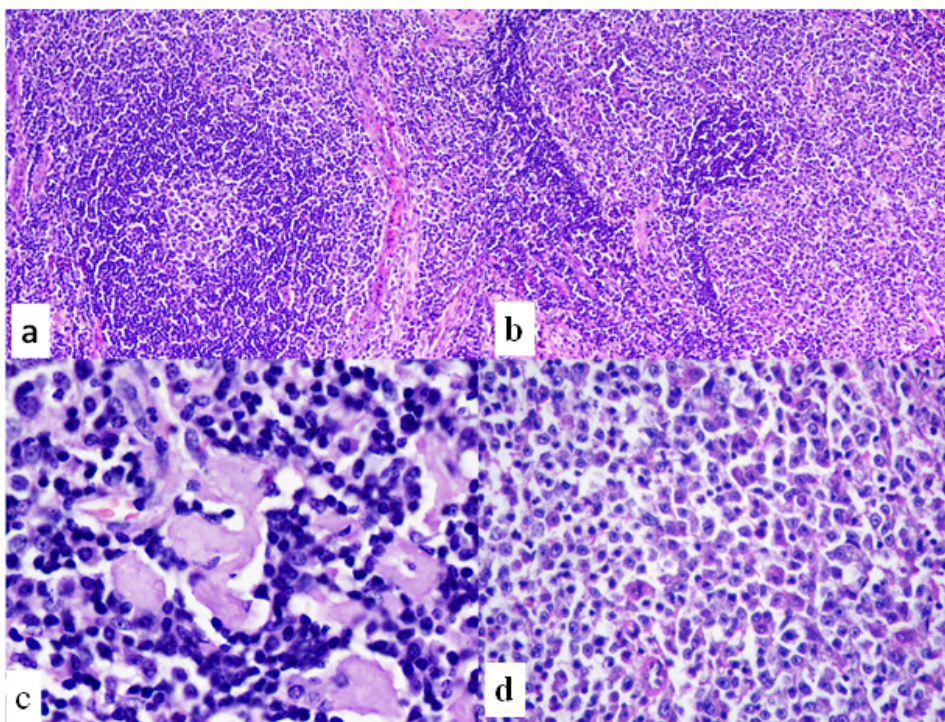

Fig. 1: Reactive lymphadenitis. **a):** Follicle with mantle zone hyperplasia (H&E 10X); **b):** Follicle lysis (H&E 10X), **c):** showing hyalinisation within arterioles of germinalcenter (H&E 20X); **d):** Monocytoid cells(H&E 20X)

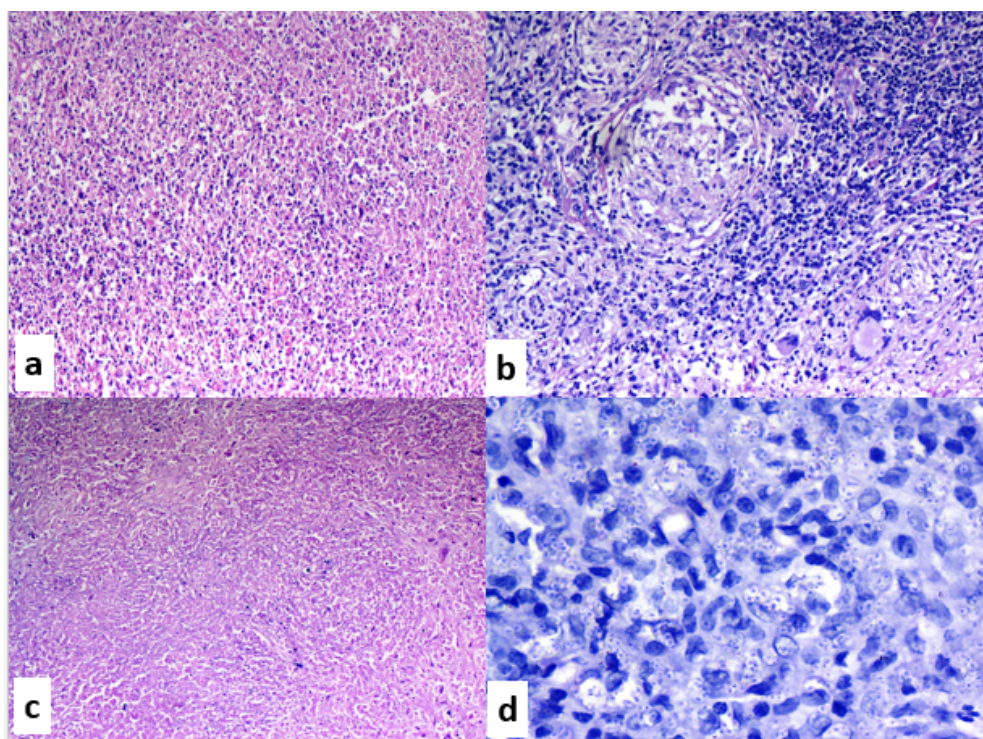

Fig. 2: Tuberculosis lymphadenitis; **a):** Neutrophilic microabscess with granular debris (H&E 10X); **b):** Granulomas (H&E 10X); **c):** Caseous necrosis (H&E 10X); **d):** Histiocytes filled with histoplasma (H&E 40X)

Table 1: The various histopathologic features evaluated in these cases are shown Morphologic features (n=36) Reactive changes

Lymph node compartment	Morphological features	No. of cases (%)
Germinal center	Size of follicles (Large)	13 (36.1)
	Follicle lysis	27 (75)
	Mantle zone effacement	14 (38.9)
	Hemorrhage	4 (11.1)
Para cortex	Endothelial cells	36 (100)
	Para cortex expansion	17 (47.2)
	Dermatopathic features	16 (44)
Sinuses	Monocytoid cells	13 (36.1)
	Sinus histiocytosis	3 (8.3)
Others	Plasmacytosis	13 (36.1)

Table 2: HIV lymphadenopathy- Type of pattern. (n=36)

Pattern	Number of cases	Percentage %
Type A	8	22.2
Type B	28	77.8
Type C	0	0

Table 3: Morphological features in Type A and Type B pattern

Lymph node compartment	Morphological features	Type A (n=8)		Type B (n=28)	
		No. of cases	%	No. of cases	%
Germinal center	Size of the follicles (Large)	6	75	7	25
	Follicle lysis	0	0	26	92.8
	Mantle zone effacement	0	0	14	50
	Hemorrhage	0	0	4	14.3
Paracortex	Endothelial cells (plump)	8	100	28	100
	Para cortex expansion	3	37.5	14	50
	Dermatopathic features	4	50	12	42.9
Sinuses	Monocytoid cells	5	62.5	8	28.6
	Sinus histiocytosis	2	25	1	3.6
Others	Plasmacytosis	4	50	9	32.1

Table 4: HIV lymphadenopathy: Correlation between pattern and CD4+ count

Pattern	CD4+ counts/ μ l
A	390
	155.5
C	0

Table 5: Comparison of morphological features of reactive lymph nodes in HIV and non HIV patients

Lymph node compartment	Morphological features	HIV +ve patients (n=36)		HIV -ve patients (n=12)		
		No. of patients	%	No. of patients	%	
Germinal centre	Size of follicle	Small	8	22.2	8	66.7
		Medium	13	36.1	4	33.3
		Large	13	36.1	0	0
	Follicle lysis	27	75	3	25	
	Mantle zone effacement	14	38.9	1	8.3	
	Hemorrhage	4	11.1	1	8.3	
Paracortex	Endothelial cells	36	100	12	100	
	Para cortex expansion	17	47.2	10	83.3	
	Dermatopathic features	16	44	7	58.3	
Sinuses	Monocytoid cells	13	36.1	4	33.3	
	Sinus histiocytosis	3	8.3	6	50	
Others	Medullary plasmacytosis	13	36.1	10	83.3	

Table 6: Tuberculosis: Microscopic features (n=33)

Features	Number of cases	Percentage
Granulomas	30	90.9
Neutrophilic micro-abscess	11	33.3
Periadenitis	10	30.3
Plasmacytosis	19	57.6
Paracortical expansion	04	12.1
AFB positivity	33	100

Table 7: Type of granulomas (n=30)

Granulomas	Discrete	Confluent	Both
Caseating(n=28)	9(32.1%)	14(50%)	5(17.9%)
Non-caseating(n=2)	0	2(100%)	0

Table 8: Correlation between micro abscess formation, CD4+ count and AFB (n=11)

CD4+ in μ l	Microabscess	AFB <1/100HPF	AFB 1-10/HPF	AFB >10/HPF
<40	6	Nil	3	3
120-160	2	Nil	1	1
>200	3	2	1	Nil

Table 9: The histological alteration seen in HIV related lymphadenopathy has been described in different terms by many authors

Current	Jaffe et al ³	Ioachim et al ⁴	Pileri et al ⁵	Schurman et al ⁶	Burns et al ⁷
Florid follicular hyperplasia	Reactive follicular hyperplasia	Type I Type II	Follicular hyperplasia	Follicular hyperplasia stage	Reactive follicular hyperplasia
Mixed	hyperplasia	Type III	Mixed	Follicular	Lymphocytic depletion
Follicular involution	Lymphocytic depletion		follicular and interfollicular hyperplasia	degenerating stage Depleted stage	
Lymphocytic depletion	Burned out		Lymphocytic depletion		

florid follicular hyperplasia and serves as reservoir of virus. This change is followed by depletion of CD4+ positive cells later. So the histological pattern shows a spectrum of changes ranging from marked lymphoid hyperplasia to marked lymphocytic depletion.¹¹

In the current study, type B pattern was observed in 28 cases (77.8%) whereas type A was seen in 8 cases (22.2%). No cases with Type C pattern were noted. Ioachim et al had described the patterns similar to the current study.⁴ Amy et al had divided HIV lymphadenopathy into four groups' i.e explosive follicular hyperplasia, mixed, follicular involution and lymphocytic depletion.¹ Lymph nodes with type A pattern showed enlarged coalescing lymphoid follicles taking serpiginous and hourglass shapes. The germinal center were often irregular and hyperplastic, with numerous apoptotic bodies and tingible body macrophages. Minor follicle lysis was present. However, a few follicles showed severe follicle lysis. The mantle zone was intact in most of the follicles and a few had thick mantle zone. There were multiple focal aggregates of monocytoïd cells located along the sub capsular sinuses, fibrous septa. One case showed castleman like features. Similar findings were observed by Paiva,¹² Ioachim,⁴ Carlo,¹³ Amy¹ and coworkers in

their studies. In type B pattern, the germinal centers were disrupted by severe follicle lysis along with mantle zone effacement. However, few well formed follicles, hyalinization within germinal center and a pronounced increase of plasma cells were also noted.

Follicle lysis superficially resembles progressive transformation of germinal centers. However, in progressive transformation the influx of mantle zone cells seems to involve the entire circumference symmetrically.

Type B pattern may represent an adverse progression from that of type A pattern and appears to represent a transition from PGL to AIDS. It was named as Type II pattern by Edwin et al¹⁴ and follicular involution by Carlo et al¹³ and Paiva et al.¹² Carlo et al has noted that hyper vascular follicular pattern with small follicles like Castleman's disease are more commonly seen in this pattern.¹³

In the present study, type B was the most common pattern encountered. All the patients with type B pattern had numerous opportunistic infections. They were diagnosed as AIDS. However, two cases with type A also had opportunistic infection. Amy et al had observed in their study that progressive lymph node histology correlates

with the clinical course of patients.¹ Hence lymph node biopsy and histologic examination can be used as an additional procedure for the treatment and care of AIDS patients. Maintenance of germinal centers depends on T-helper cells, and the disappearance of germinal centers from a hyperplastic lymph node is a morphologic clue to a significant loss of these cells.¹⁵

The CD4 T lymphocyte count progressively decreased with progression of disease is represented by patterns of reactive change from type A to type B. These findings are similar to those of various workers (Edwin et al,¹⁴ Amy et al,¹ Paiva et al.¹²).

The various microscopic features of HIV lymphadenopathy are however may not be specific. To evaluate this, in the present study all morphological features were compared with 12 known non HIV cases. It was found that small sized well formed lymphoid follicles were more commonly seen in non specific reactive hyperplasia and follicle lysis was absent. HIV lymphadenopathy showed enlarged coalescing lymphoid follicles taking serpiginous and hourglass shapes. Most of the cases showed follicle lysis. Rest of the features like dermatopathic, paracortex expansion, monocytoid B cell, and hemorrhage within germinal cells were seen in both the groups

Tuberculosis was the second most important cause of lymphadenopathy in the current study. In studies conducted by 'Chaisson et al¹⁶ and Duncanson¹⁷ and coworkers, it was noted that TB usually precedes the diagnosis of AIDS, presumably because TB is more virulent than other HIV associated pathogens. Their data also confirms that TB is an AIDS related opportunistic infection characterized by atypical clinical and radiological features and poor survival.

Gnana et al¹⁸ noted a greater prevalence of extrapulmonary and disseminated forms of TB in HIV positive individuals than in immunocompetent patients. It is important to recognize this as it is an AIDS defining illness. The most frequent forms are lymphadenitis and miliary disease.

Lymph nodes are commonly infected by mycobacterium in patients with AIDS. In such patients, abscesses and purulent inflammation comprise a significant component of the histologic features of tuberculous lymphadenitis. Morphologically, in addition to the presence of polymorphs, the other criterias for the diagnosis are caseous necrosis and granulomas, of which the former is the most specific and sensitive as shown by Arora et al,¹⁹ Nambuya et al,²⁰ Wannakrairot et al.²¹ It is seen that granulomas tend to be less numerous in AIDS than in non AIDS patients.²¹ The various studies show that granulomas with epithelioid cells though not a definitive diagnostic feature, are indicative of tuberculosis unless proved otherwise. The presence of necrosis should always trigger special studies for mycobacteria. The yield of stainable AFB with necrotic debris is much higher in the later cases than in patients with granulomatous inflammation. If non caseous granuloma

are found one should also rule out opportunistic fungal infections, of which Candida, Cryptococcus neoformans, Histoplasma capsulatum have been reported in HIV positive patients. Hence, in cases with non caseating granulomas, AFB stain is very useful to identify tubercle bacilli and thereby ascertain the etiology of the granulomatous process. Hence the gold standard for a definitive diagnosis of tuberculosis rests on the demonstration of AFB on histopathology or by culture studies.

Atypical mycobacterial infections are also seen with an increased frequency in patients with AIDS, the most common being the Mycobacterium Avium Intracellulare complex. Two cases were diagnosed in the present study. Micro abscess are more commonly seen in this though it is not specific. Kraus et al²² had opined that culture should be done in presence of microabscess and ill defined granulomas to rule out atypical mycobacteria.

Histoplasmosis is a systemic infectious disease that appears to be the second most life threatening mycosis in patients with AIDS. The predominant pathologic features in the affected organ are marked histiocytic proliferation. In the current study two cases of histoplasmosis were diagnosed and both the patients had CD4+ counts less than 30/ μ l. The major differential diagnosis on light microscopy includes Cryptococcus Neoformans, Leishmania, and Toxoplasmosis. Mucicarmine and PAS clearly stain the capsule of Cryptococcus neoformans whereas Histoplasma remain unstained. Toxoplasmosis is smaller and is not intracellular. Leishmania do not stain with silver. Bates et al,²³ Jayaram and co-workers²⁴ have also documented lymph nodes histoplasmosis in their studies.

Non Hodgkin lymphoma is a common neoplasm in AIDS patients. Ioachim,⁴ Jayaram²⁴ and coworkers have also documented a few cases of non Hodgkin lymphoma in their studies.

No case of Hodgkin lymphoma or Kaposi sarcoma was identified in the present series. Similarly none of the studies conducted in India have documented nodal Kaposi sarcoma.

6. Conclusion

Lymph nodes biopsy is a valuable tool in the evaluation of HIV positive patients to identify the cause of lymphadenopathy. In addition to providing evidence of infectious disease like tuberculosis, it is of value even in those patients with reactive changes since the morphologic patterns encountered generally parallel their clinical course.

7. Source of Funding

None.

8. Conflict of Interest

None.

References

- Chadburn A, Metroka C, Mouradian J. Progressive lymph node histology and its prognostic value in patients with acquired immunodeficiency syndrome and AIDS-related complex. *Human Pathol.* 1989;20(6):579–87.
- Knowles DM, Johns D. AIDS associated lymphoid proliferation. Neoplastic hematopathology, 2nd edition;.
- Jaffe ES, Clark J, Steis R. Lymph node pathology of HTLV and HTLV associated neoplasms. *Cancer Res.* 1985;45:4662–4.
- Ioachim HL, Rateeh H, In. Human immunodeficiency virus lymphadenitis of salivary gland. In: Ioachim's lymph node pathology. 3rd ed. Philadelphia: Lippincott: Williams and Wilkins; 2002. p. 104–6.
- Pileri S, Rivano MT, Raise E, Gualandi G, Gobbi M, Matuzzi M, et al. The value of lymph node biopsy in patients with the acquired immunodeficiency syndrome (AIDS) and the AIDS-related complex (ARC): a morphological and immunohistochemical study of 90 cases. *Histopathol.* 1986;10(11):1107–29.
- Schuurman H, Kluin PM, Meijling FHG, Unnik JAV, Kater L. Lymphocytes status of lymph node and blood in acquired immunodeficiency syndrome (AIDS) and the AIDS related complex. *J Pathol.* 1985;147:269–80.
- Wood GS, Burns BF, Dorfman RF. The varied histopathology of lymphadenopathy in the homosexual male. *Am J Surg Pathol.* 1985;9(4):287–97.
- Tourneau AL, Audouin J, Diebold J, Marche C, Tricottet V, Reynes M. LAV-like viral particles in lymph node germinal centers in patients with the persistent lymphadenopathy syndrome and the acquired immunodeficiency syndrome-related complex: An ultrastructural study of 30 cases. *Human Pathol.* 1986;17:1047–53.
- Ioachim HL, Cronin W, Roy M, Maya M. Persistent Lymphadenopathies in People at High Risk for HIV Infection: Clinicopathologic Correlations and Long-Term Follow-Up in 79 Cases. *Am J Clin Pathol.* 1990;93(2):208–18.
- Rashleigh-Belcher HJC, Carne CA, Weller IVD, Smith AM, Russell RCG. Surgical biopsy for persistent generalized lymphadenopathy. *Br J Surg.* 1986;73(3):183–5.
- Mahe E, Ross C, Sur M. Lymphoproliferative Lesions in the Setting of HIV Infection: A Five-Year Retrospective Case Series and Review. *Pathol Res Int.* 2011;2011:1–12.
- Paiva DD, Morais JC, Pilotto J, Veloso V, Duarte F, Lenzi HL. Spectrum of Morphologic Changes of Lymph Nodes in HIV Infection. *Memórias do Instituto Oswaldo Cruz.* 1996;91(3):371–9. doi:023.
- Baroni CD, Uccini S. The Lymphadenopathy of HIV Infection. *Am J Clin Pathol.* 1993;99(4):397–401.
- Edwin P, Ewing. Primary lymph node pathology in AIDS and AIDS related lymphadenopathy. *Arch pathol Lab Med.* 1985;109:977–981.
- Chadburn A, Abdul-Nabi AM, Teruya BS, Lo AA. Lymphoid Proliferations Associated With Human Immunodeficiency Virus Infection. *Arch Pathol Lab Med.* 2013;137(3):360–70.
- Chaisson RE, Schechter GF, Theuer CP, Rutherford GW, Echenberg DF, Hopewell PC. Tuberculosis in Patients with the Acquired Immunodeficiency Syndrome: Clinical Features, Response to Therapy, and Survival. *Am Rev Respir Dis.* 1987;136(3):570–4.
- Duncanson FP, Hewlett D, Maayan S, Estepan H, Perla EN, McLean T, et al. Mycobacterium tuberculosis infection in the acquired immunodeficiency syndrome. A review of 14 patients. *Tubercle.* 1986;67(4):295–302.
- Sundaram G, Donald M, Maniatis RJ, T. Tuberculosis as a manifestation of the acquired immunodeficiency syndrome (AIDS). *JAMA.* 1986;256:362–6.
- Arora B, Arora D. Fine Needle Aspiration Cytology in tuberculous lymphadenitis. *Ind J Med Res.* 1991;p. 189–92.
- Nambuya A, Sewankambo N, Mugerwa J, Goodgame R, Lucas S. Tuberculous lymphadenitis associated with human immunodeficiency virus (HIV) in Uganda. *J Clin Pathol.* 1988;41(1):93–6.
- Wannakrairot P, Leong TYM, Leong ASY. The morphological spectrum of lymphadenopathy in HIV infected patients. *Pathol.* 2007;39:223–7.
- Kraus M, Benharroch D, Kaplan D, Sion-Vardy N, Leiberman A, Dima H, et al. Mycobacterial cervical lymphadenitis: the histological features of non-tuberculous mycobacterial infection. *Histopathol.* 1999;35(6):534–8.
- Bates ME, Tannex A, Suvarna SK. Use of FNAC for investigating lymphadenopathy in HIV positive patients. *J Clinical Pathol.* 1993;46:564–6.
- Jayaram G, Chew MT. Fine Needle Aspiration Cytology of Lymph Nodes in HIV-Infected Individuals. *Acta Cytologica.* 2000;44(6):960–6.

Author biography

Lakshmi Agarwal Assistant Professor

Rajeev Saxena Senior Professor

Geetha V Senior Professor

Manmohan Agrawal Consultant Oncosurgeon

Rishab Mathur MBBS Student

Cite this article: Agarwal L, Saxena R, Geetha V, Agrawal M, Mathur R. Spectrum of morphological changes in lymph nodes of HIV infected patients with lymphadenopathy. *Indian J Pathol Oncol* 2020;7(2):228-234.